



OUTPATIENT ASSESSMENT FORM

DATE: 03 NOV 2018 TIME: 8:16

File No: 008241

Name: Nesreen Abdulhadi Sex: F Nationality: JOR Age: 36
 Occupation: Housewife LCB: Marital Status: Married
 QID. No: 2784000103 F Husband's / Wife's Name: Mohammed Salih
 Address: Jami Hajel Mobile No: 55316668* Residence Phone: -
 55166998

Pulse	BP	Temperature	Respiratory Rate:	Weight Height	Pain Score	Head Circum (Pedia)	Nurse ID/Signature

Presenting complain and duration : _____

History of Present Illness : _____

Allergies: ☐ Medication ☐ No ☐ Yes ☐ Food ☐ No ☐ Yes

Others If Yes, Specify: _____

Past History (Medical / Surgical / Psychological): ☐ No ☐ Yes If Yes Specify _____Review Of Systems: ☐ Not Significant ☐ Significant_Specify: _____Family History: ☐ No ☐ Yes If Yes Specify _____Current Medications: ☐ No ☐ Yes If Yes Specify

1. _____ 4. _____ 7. _____

2. _____ 5. _____ 8. _____



DR. LEILA HAMID HASSAN

File No.: 008241

Nationality: JOR

GYNAECOLOGICAL SHEET

Name: Nesreen Abdulghani Khalid Age: 36 yrs
Occupation: Housewife Marital Sate: 11 yrs
ID. No: 27840001037 Husband's Name: Mohammed Salih Alshahwani
Address: Bani Hajer Mobile Phone: 55316668 * Residence Phone: 55166998

SYMPTOMS:
• Loop (Merina) inserted 2011
• Post coital Pain

Medical History: Black conear for SLE, vitD + Ca P.H. SLE G1/2A + low vitD F.H. SLE her sister

MENSTRUAL HISTORY:

Menarche: 15 L.M.P. 04-01-2015
Menstrual Habits: before Regular but 2 yrs ago become irregular + amount
Menstrual Symptoms: primary dysmenorrhea Menopause:
Parity: P 3 Abortion 2 (complete) Ectopic LCB 2010 8

29 - NVD

EXAMINATION

General Examination: Ht. 158 cm Wt. 65 Kg BMI Kg/m² Bp 100/ mm Hg
looks well & mild pallor No skin rash, No joint swelling
nor deformity
Chest, C.V.S.

Abdomen: XIAD

Breasts:

PELVIC EXAMINATION:

Speculum Exam. Thin black to brown v. discharge
Bimanual Exam. Cervix - Normal sized is small 2.3 cm
Rectal Exam. Abd - a/s - Loop in place RFR uterus

Investigation Requested:

Diagnosis: Loop check up

Plan of Management: Reassurance

Next Appointment: -

weak

DATE	FOLLOW UP	NEXT VISIT
20-9-15 62.15 kg 110/70	LMP= 16/9/15 -- for follow up Rt ovarian cysts Fv u/s Art uterus E-T 34mm The Rt ovary 3 bleeding 12-4mm + 8mm the Lt ovary small No bleeding No cyst Dr. Ebtessam Abdullah (نساء وتوليد) ترخيص رقم (6885) License No. (6885)	17/3
18.10.15	BHcg: Negative	
22/10/15 110/70 62.6 kg	Complain → 1- irregular cycle + itching vaginal. for long time. since loop insertion She remove loop in february after loop remove, stop for 2-3 months and bleed for 18 day • LMP 16/9/2015 • -ve B in 18/10/2015. P₃ last 2010. • Ex • Chest free • Abd gases distension. • Breast galactorrhea. • ut of vagina + Secondary Amenorrhea prolactin to repeat Duphaston every cycle to regulate period open Dr. Wafaa Mohamed Abdelmagid (نساء وتوليد) ترخيص رقم (3800) License No. (3800)	
(fee) 25 OCT 2015	Patient informed about prolactin-89. by Dr. Wafaa.	
27-10-15 62.2 110/70	refer to CT pituitary Gland.	

DATE	FOLLOW UP	NEXT VISIT
1-2-17 67.15 kg 100/70	clo v spotting few days since delivery until Now A° (4/12/80) T-vuls ARF uterus ET 3m one bleeding in R ovary 12mm + Lt ovary 8mm No fcd S/E CX → Normal + yellow to white discharge - & advice to do her baby for contraception by Dr. Leila or Dr. Wafaa - ok د. ابتسام عبد الله الطبيب Dr. Ebtisam Abdullah طبيب عام (نساء وتوليد) ترخيص رقم (6685) License No. (6685)	
25/7/17 69.4 120/80	P Abdominal on 9/1/17 clo Pelvic Pain T-vuls ARF uterus ET 9m Rt ovary Normal Lt + two leading 12.6mm + 16mm No fcd Reassurance ~ R د. ابتسام عبد الله الطبيب Dr. Ebtisam Abdullah طبيب عام (نساء وتوليد) ترخيص رقم (6685) License No. (6685)	2 wk
26-10-17 67.5 110/80	Lup = 3/10/17 clo v. discharge, itching No smelling S/E CX → Normal + white discharge → Normal vagina → R. Relay د. ابتسام عبد الله الطبيب Dr. Ebtisam Abdullah طبيب عام (نساء وتوليد) ترخيص رقم (6685) License No. (6685)	Relay
20-10-18 65.6 110/80	P NVD ♂ 3.6 kg (27-9-18) completely lactating want to check the small Episiotomy - o/e menstruating Now & want	

DATE	FOLLOW UP	NEXT VISIT
19.8.2019	BIKINI Hair removal SOPRANO done: 4X UP 5 8 DOWN 7: 7 Back 10 10 6:30 6:30	
14 NOV 2019	BIKINI Hair removal (folikano) 4X F: 0 E: 6 G: 150	
14.11.19	UMP 31.10.19 C/O = vaginal discharge & itching lower backache & bilateral loin pain & couldn't control urine - - has menarche 1 yr ago - - Known case of SLE - not on th. - She has history of perforated uterus & menarche before, ended & laprotomy. A/G = cooperative - not pale. - vital signs stable. abd- = abd. soft - mild tenderness in suprapubic area & not surgical abd. » ulS → abd. = menarche in place - A/H normal size uterus. T.V.S = menarche in place - not penetrating the fundus - there is Rt ov. cyst - 26.9mm Simple & negative doppler - normal lft ov. & small follicles - no FFCDS - speculum = wide introitus & vagina & cysto-rectocele & whitish vag. discharge ex looks normal - thickness ≈ 2mm - pt reassured - advised to do Kegel exercise & advised to go to	



DATE	FOLLOW UP	NEXT VISIT
19/9/21 110/70 71.1	LMP - 05/07/21 c/o delayed period she is vaccinated 28/5/21 T-vuls A⁺ = uterus ET 8.5mm Rt ovary cyst 27mm & fluid lt ovary no fcd. on the Tib of Prob turn white cheesy material → R. gaur	
14-2-22	FACE HAIR REMOVAL CYCLOSURE (18mm) ALEX PW: 40 J: 11 SS: 18 BIKINI HAIR REMOVAL (SOPRANOICE) F: 6 E: 8 G: 300	
26.4.22	Face hair removal Cyclosure (18mm) Alex PW : 40 J : 11 RR : 1.5 Bikini Hair removal Sopranoice F : 6 E : 8 G : 300	
6.6.22	Face LHR Cyclosure (18mm) Alex PW : 40 J : 11 RR : 1.5	
29.8.22	com she is complain of Increase growth of hair because she is	

د. عتبات عبد الله الطيب
 Dr. Ebtessam Abdallah
 (طبيب عام / عام و توليد)
 License No. 26285

DATE	FOLLOW UP	NEXT VISIT
18.01.23	Face Hair Removal PW: 40 J: 12 RB: 1.5	
26-2-23	FACE HAIR REMOVAL Cynosure (18mm) ALEX PW: 40 J: 12 RB: 1.5	
11-4-23	FACE HAIR REMOVAL Cynosure (18mm) ALEX PW: 40 J: 12 RB: 1.5	
18-5-23	BIKINI HAIR REMOVAL (SopranoICE) F: 6 E: 8 G: 300	
10-6-23	FACE HAIR REMOVAL Cynosure (18mm) ALEX PW: 40 J: 11 RB: 1.5	
19-8-23	FACE HAIR REMOVAL Cynosure (18mm) ALEX: PW: 40 J: 12 RB: 1.5 BIKINI HAIR REMOVAL (SopranoICE) F: 6 E: 8 G: 300	

DATE	FOLLOW UP	NEXT VISIT
24-12-23	Face hair removal cyanoac (18mm) Alex J : 12 PW : 40 RR : 1-5 Botox 6 Units new + 16 units (old were kept) inject rest of volift. HM	What is left about LOT: 1000549422 EXP: 2024.09 LOT: 1000549422 Dr. Hoda Ahmed Mc Dr. Laila Hamid Medical Center W.L.L Dermatology License No. (TP124719)



Dermatology Department

Prof. Dr. Hoda Moneib

Dermatology and Cosmetology Consultant

Patient Name: Nesreen Abdulghani

Injection date: 07 DEC 2023

- ☐ 1st injection
☐ 2nd injection
☐ 3rd injection
☐ Touch up visit

Other: _____

1. Follow up of Botox
2. + mesobotox
3. _____
4. one volift
5. _____
6. _____
7. _____
8. _____
9. _____
10. _____



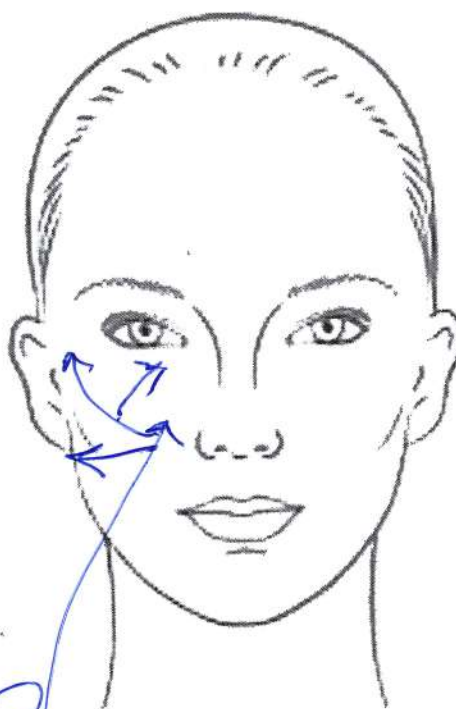

Handwritten signature: HMO

07 DEC 2023

VOLIFT w Lido
LOT: 1000549422
EXP: 2024.09
1x1.0mL





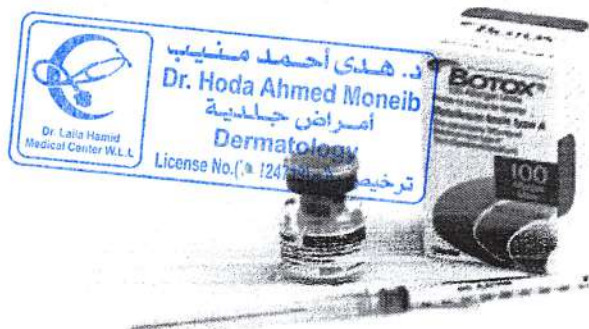

Dermatology Department

Prof. Dr. Hoda Moneib

Dermatology and Cosmetology Consultant

Patient Name: Nesreen Abdulghani

Injection date: 28-11-23

- ☐ 1st injection
☒ 2nd injection
☐ 3rd injection
☐ Touch up visit

Other: _____

1. G: 16
2. F: 11 + 2
3. C: 12
4. _____
5. _____
6. _____
7. _____
8. _____
9. _____
10. _____

Handwritten signature

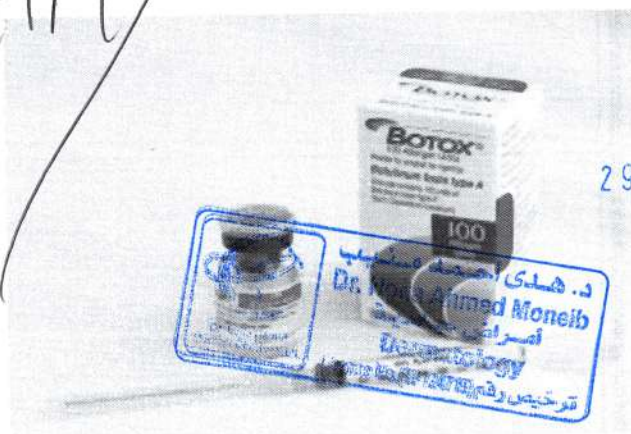

29 NOV 2023

J. VOLUMA W LIDO
LOT: 1000541582
EXP: 2024.08
1x1.0mL

J. VOLUMA W LIDO
LOT: 1000541582
EXP: 2024.08
1x1.0mL

VOLIFT w Lido
LOT: 1000539019
EXP: 2024.07
1x1.0mL



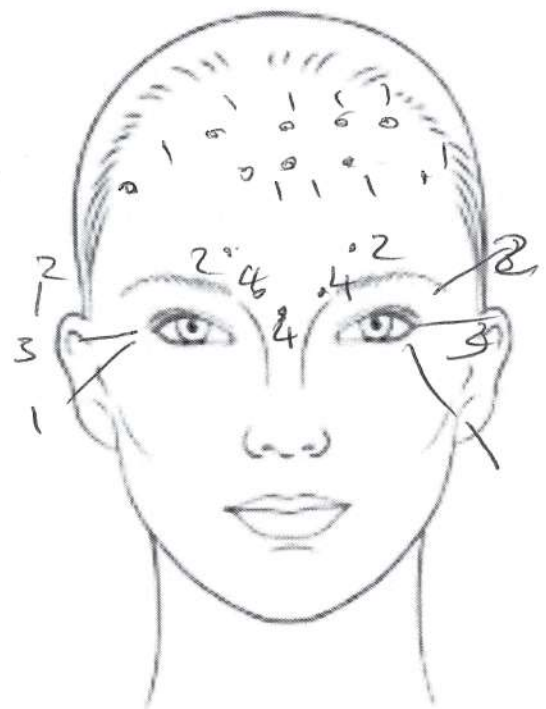

Name : NESREENABDUL GHANIFile Number : 008241

Date	Cycle Day	Drugs	Endometrium	Right Ovary	Left Ovary
5.3.15 100/70 63.4	21.2.15 D13	-	0.61cm	Small No Leading Follicles	2 leading follicles 20mm 19mm Ehm
28.9.15 61 110/70	16.9.15 D13	—	9mm	2 follicles 18mm 17mm 2u	One body 18mm

د. ايتسان عبد الله الطبيب
Dr. Etesan Abdullah
طبيب عام (تخصص نسائية)
ترخيص رقم (6685) License No. (6685)

د. ايتسان عبد الله الطبيب
Dr. Etesan Abdullah
طبيب عام (تخصص نسائية)
ترخيص رقم (6685) License No. (6685)

Notes:



مختبرات هايكرو هيلث

Micro Health Laboratories

.....for precious life

TEST RESULT REPORT

Patient Name : Ms. Nesreen Abdulghani
 Age/Gender : 36 Yrs / Female
 Sample Collected : At Lab
 Ref By Doctor : Dr. Ebtisam Abdullah Eltayib Elsheikh
 Ref By Clinic : Dr. Leila Hamid Medical Center

MRN No : MHLQ17060013905
 Lab No : 170600014023
 Entrance Date : 06.06.2017 21:35
 Exit Date : 07.06.2017 07:27
 Ext. Ref. Num : 8241

ENDOCRINOLOGY

TEST NAME	RESULT	REFERENCE RANGE	UNIT
Beta HCG	1270.11	Non pregnant ladies: < 5.00 Pregnant Ladies: Weeks Mean Limits 4 - 5 7,400 1,500 - 23,000 5 - 6 32,800 3,400 - 135,300 6 - 7 52,000 10,500 - 161,000 7 - 8 74,000 18,000 - 209,000 8 - 9 100,000 37,500 - 219,000 9 - 10 105,000 42,800 - 218,000 10 - 11 96,000 33,700 - 218,700 11 - 12 75,300 21,800 - 193,200 12 - 13 66,700 20,300 - 166,100 13 - 14 65,900 15,400 - 190,000 2nd Trimester 26,150 2,800 - 176,100 3rd Trimester 27,200 2,800 - 144,400	mIU/ml

Note : Test run by Abbott ARCHITECT PLUS Ci4100.

----- END OF REPORT -----



Printed On : 07.06.2017 8:01 Page 1 of 1

Disclaimer: All test results reported by us is performed using the nationally accredited testing equipment and standard procedures. All data and test results presented in the reported document is the characteristics of the sample we have received were analyzed and/or calculated at that specific point of time. Please correlate clinically before reaching to final conclusion.

More than a decade in diagnostic services

Arlene E. Seminiano
 BS MT, RMT, MLS (ASCP)
 (SCH-LS-4520)
 Laboratory Technologist

Dr. Shrikant Patwardan
 MD
 (SCH-LS-4885)
 Medical Biochemistry

Dr. Regi Sukhmani
 MBBS, MD
 (SCH-LS-5878)
 Specialist Histopathologist and
 Cytopathologist

Help Desk Tel : 4469 7169. Tel : 4450 6383
 Fax : 4451 6822. Po Box : 31034 Doha-Qatar

helpdesk@microhealthcare.com, info@microhealthcare.com
 www.microhealthcare.com

DEPARTMENT OF BIOCHEMISTRY

AH-QF-BC-35

Patient Name	Mrs. NISREEN SHAMMOUT		
UHID	ASH1.0000329389	Age	37Yr 0Mth 3Days
W/BNo/RefNo	OP	SIN \ LRN	10112772 \ 10112773 \ 3170900
Collected on	11/12/2015 12:03:49 PM	Specimen	Serum
Reported on	11/12/2015 05:12:47 PM	Received on	11/12/2015 03:56:49 PM
Ref Doctor	Dr. JAYASHREE GOPAL	PatSer No.	CSNOPP205097
UHID			

TEST NAME	RESULT	BIOLOGICAL REFERENCE INTERVALS	UNITS
FREE T4 - SERUM (Chemiluminescence)	1.1	Adult(20-87yrs): 0.8 - 1.8	ng/dL
TSH: THYROID STIMULATING HORMONE - SERUM (Chemiluminescence)	0.8	Adults(14 - 120 Years) : 0.42 - 4.2 Pregnancy: 1st Trimster : 0.10 - 2.5 2nd Trimster : 0.20 - 3.0 3rd Trimster : 0.30 - 3.0	µIU/mL
FSH: FOLLICLE STIMULATING HORMONE - SERUM (Chemiluminescence)	7.1	Adult Women: Follicular Phase: 1.4 - 9.8 Mid Cycle: 0.2-17.2 Luteal Phase: 1.1-9.2 Postmenopausal: 19.3-100.6	mIU/mL
LH: LEUTEINIZING HORMONE - SERUM (Chemiluminescence)	3.1	Female: Follicular Phase: 1.7 - 15.0 Midcycle Peak: 21.9 - 56.6 Luteal Phase: 0.6 - 16.3 Pregnant: <0.1 - 1.5 Contraceptive: 0.7 - 5.6 Post Menopausal: 14.2 - 52.3 Adult Female: 3.8 - 23.0	mIU/mL
PROLACTIN - SERUM (Chemiluminescence)	1.2 *	0800hrs - 1200hrs: 5 - 25 1200hrs - 2000hrs: 5 - 15 2000hrs - 0800hrs: 0 - 10 Adult(0800 - 0900hr: Unrestricted Activity): < 120 (2400hr: Supine): < 85 Newborn: 10 - 185 Adult(25 - 85 Years): 135 - 449	ng/mL
CORTISOL - SERUM (AM) (Chemiluminescence)	6.6		µgm/dL
ADRENO CORTICO TROPHIC HORMONE - ACTH - PLASMA (Electrochemiluminescence:ECLIA)	17.3		pg/mL
INSULIN LIKE GROWTH FACTOR - 1(IGF-1) - SERUM (Chemiluminescence)	52.3 *		ng/mL

Keep the records carefully and bring them along during your next visit to our hospital

For enquires, appointments & Telemedicine consultations contact : **044 60601066**

DEPARTMENT OF BIOCHEMISTRY

ASH-QRF-BC-11

Patient Name	Mrs. NISREEN SHAMMOUT		Age	37Yr 0Mth 3Days	Gender	Female
UHID	ASH1.0000329389		SIN \ LRN	10112769 \ 10112771 \ 3170900		
W/BNo/RefNo	OP		Specimen	Plasma		
Collected on	11/12/2015 12:03:49 PM		Received on	11/12/2015 12:41:55 PM		
Reported on	11/12/2015 01:46:53 PM		PatSer No.	CSNOPP205097		
Ref Doctor	Dr. JAYASHREE GOPAL					

UHID



TEST NAME	RESULT	BIOLOGICAL REFERENCE INTERVALS	UNITS
GLUCOSE - SERUM / PLASMA (FASTING)	84	70 - 100	mg/dL
URINE GLUCOSE(FASTING):(Strip Method)	Nil	Nil	
SODIUM - SERUM / PLASMA	137	130 - 145	mmol/L
Comments : (Note : Kindly correlate the values with clinical findings)			

Report Status:Final

*** END OF REPORT ***

CHECKED BY 111191

Printed On : 12/12/2015 11:02:12 AM

S. Danalakshmi
DR. S.DANALAKSHMI, MD
HOD BIOCHEMISTRY

Keep the records carefully and bring them along during your next visit to our hospital

For enquires, appointments & Telemedicine consultations contact : **044 60601066**

An'ab Laboratories & Radiology

Tel.: 4 137 3880 - 4437 3881 - Fax: 4435 7916
 Al Wa'ib Street, Near Petrol Station, Villa No. 7
 P.O. Box : 17043 - DOHA - QATAR

**مختبرات وأشعة عنب**

تليفون : ٤٤٣٧٣٨٨٠ / ٤٤٣٧٣٨٨١ - فاكس : ٤٤٣٥٧٩١٦
 شارع الوعب ، بالقرب من محطة البنترول ، فيلا رقم ٧
 ص.ب : ١٧٠٤٣ - الدوحة - قطر

PATIENT'S NAME NESREEN ABDULGHANI**36 Yrs Female****ID NO**

-

REF NO

008241

REPORT NO201904 *WAPPA***REFERRED BY**Dr. ~~EBTSAM~~ ABDULLA.**DATE**

24 10 2015

HORMONE**TEST****RESULT****UNIT****NORMAL RANGE****PROLACTIN**

89.0*

ng/ml

Up to 25

1869*

mIU/l

Up to 525

LAB TECHNOLOGIST



Email : annablabdoha@yahoo.com, info@anablab.com
 www.anablab.com



مختبرات البرج الطبية
Al Borg Medical Laboratories

Patient Name : Nisreen Abdulhadi
Acc. No. : 33154152
Contract. : Dr. Layla Bashir
Patient No. : 008241

Sample Date : 23/04/15 21:06
Report Date : 25/04/15 10:00

Branch : Qatar Waab Age : 36 Year Patient Sex : Female

Chemistry Unit

Test	Result	Unit	Ref. Range
Beta Human Chorionic Gonadotrophin	0.334	mIU/mL	Non pregnant < 5.3 3 weeks 5.8 - 71.2 4 weeks 9.5 - 750 5 weeks 217 - 7,138 6 weeks 158 - 31,795 7 weeks 3,697 - 163,563 8 weeks 32,065 - 149,571 9 weeks 63,803 - 151,410 10 weeks 46,509-186,977 12 weeks 27,832-210,612 14 weeks 13,950 - 62,530 15 weeks 12,039 - 70,971 16 weeks 9,040 - 56,451 17 weeks 8,175 - 55,868 18 weeks 8,099 - 58,176

Reviewed By:

Dr. Hisham El-Banawy
Antomical & Clinical Pathology
License No. 3403

Dr. Hisham El Banawy

Verified By : Mohamed Fakhr
Printed By: System



مختبرات البرج الطبية
Al Borg Medical Laboratories

Patient Name : Nisreen Abdulhadi
Acc. No. : 33154152
Contract. : Dr. Layla Bashir
Patient No. : 008241

Sample Date : 23/04/15 21:06
Report Date : 25/04/15 10:00

Branch : Qatar Waab Age : 36 Year Patient Sex : Female

Chemistry Unit

Test	Result	Unit	Ref. Range
Beta Human Chorionic Gonadotrophin	0.334	mIU/mL	Non pregnant < 5.3 3 weeks 5.8 - 71.2 4 weeks 9.5 - 750 5 weeks 217 - 7,138 6 weeks 158 - 31,795 7 weeks 3,697 - 163,563 8 weeks 32,065 - 149,571 9 weeks 63,803 - 151,410 10 weeks 46,509-186,977 12 weeks 27,832-210,612 14 weeks 13,950 - 62,530 15 weeks 12,039 - 70,971 16 weeks 9,040 - 56,451 17 weeks 8,175 - 55,868 18 weeks 8,099 - 58,176

Reviewed By:


Dr. Hisham El-Banawy
Antomical & Clinical Pathology
License No. 3403

Dr. Hisham El Banawy

AH-QF-RD-04

DEPARTMENT OF RADIOLOGY

Patient's Details : Mrs. NISREEN SHAMMOUT | F | 37 Years
UHID : ASH1.0000329389
I.P.No./Bill No. : CSNOPP204550 Ward/Bed No. : OP/
DRN : 415038651 Received on : 9-Dec-2015 15:02
Referring Doctor : LAKSHMI NARAYAN Reported On : 10-Dec-2015 8:38:09

MRI BRAIN WITH CONTRAST

CLINICAL INFORMATION
Increased prolactin levels.

PROTOCOL

Ax & Sag T1, Ax T2, ax FLAIR, DWI, FFE, Ax, Cor and sag T1 post contrast sequences were studied. Dynamic high resolution sections (3mm) of the sella were studied after administration of intravenous contrast over 2 minutes at 7 seconds interval.

FINDINGS

Partial empty sella is seen. The pituitary gland shows concave superior margins and normal signal intensity. The gland enhances uniformly on dynamic contrast imaging with no suspicious foci. The pituitary stalk is deviated to the right side. Suprasellar cistern is normal. Optic nerve and chiasm are normal.

The cerebral neuroparenchyma shows normal gray white matter differentiation and anatomical configuration with no abnormal signal intensity or enhancement. Bilateral basal ganglia, thalami, internal and external capsules are normal.

No infarcts/hemorrhage/space occupying lesion seen.

No midline shift or mass effect seen.

Brain stem and cerebellum are normal.

No mass seen in the cerebello - pontine angle region.

Ventricles and cisterns are normal. No hydrocephalus.

Flow voids of the intracranial segments of the ICA and basilar artery are maintained.

The superior sagittal sinus is patent.

Visualised sections of the paranasal sinuses and orbits are normal.

CONCLUSION

1. MR imaging reveals partial empty sella with no suspicious foci of pituitary microadenoma.
2. Normal MR imaging of neuroparenchyma.

Dr. Ravindran
Dr. K. Srinivasan


Dr. Jayaraj Govindaraj

Keep the records carefully and bring them along during your next visit to our hospital

For enquires, appointments & Telemedicine consultations contact : **044 60601066**

DEPARTMENT OF RADIOLOGY

Patient's Details	: Mrs. NISREEN SHAMMOUT	F 37 Years
UHID	: ASH1.0000329389	Ward/Bed No. : OP /
I.P.No./Bill No.	: CSNOPP204550	Received on : 9-Dec-2015 15:02
DRN	: 415038653	Reported On : 10-Dec-2015 13:01:20
Referring Doctor	: LAKSHMI NARAYAN	

MRI CERVICAL SPINE WITH WHOLE SPINE SCREENING

CLINICAL INFORMATION

Increased prolactin levels.

PROTOCOL

Sag and ax T1, T2 and sag STIR sequences of the cervical spine were performed.

FINDINGS

The cervical spinal cord shows normal signal intensity. Cervico medullary junction is normal. No intra or extra medullary mass seen. Visualised sections of the brain are normal.

Vertebrae show normal marrow signal intensity. The bodies, transverse and spinous processes and pedicles of all the visualised vertebrae are normal. No fracture or compression.

The cranio-vertebral junction appears normal.

The atlanto axial articulation is maintained.

Bilateral carotid and vertebral arteries appear normal.

Pre and para vertebral soft tissues are normal.

SCREENING OF DORSAL AND LUMBAR SPINE reveals normal spinal cord and conus medullaris which terminates at upper end plate of L1 vertebra. Vertebrae show normal signal intensity. No disc bulge.

CONCLUSION

Normal MR imaging of the spine.

Dr. Ravindran
Dr. K. Srinivasan


Dr. Jayaraj Govindaraj

Keep the records carefully and bring them along during your next visit to our hospital

For enquires, appointments & Telemedicine consultations contact : **044 60601066**

**MRI REPORT**

Report No : 124836

Patient ID : 191771

Name : NISREEN SHAMMOUT

Nationality : JORDAN

Referred By : Dr.WAFAA MOHD. A. MAGID

Date : 04-NOV-2015

Sex/Age : F/ 37 y / 1 m / 15 d

Bill Date : 03-NOV-2015

Bill No : 519567

**MRI EXAMINATION OF THE OF THE SELLA REVEALED:**

Technique of examination:

" Sagittal T1 & T2 WtIs.

" Coronal T1 & T2 WtIs .

" Axial T2 & Flair brain WtIs..

" Post Gadolinium DTPA Sagittal, Axial & Coronal T1 WtIs

MRI Findings:

" Partially empty sella is noted with average size of the pituitary gland and normal enhancement with no MR evidence of focal areas of abnormal signals, enhancement pattern or focal bulges detected.

" Pituitary stalk slightly deviated to right.

" No supra-sellar lesions.

" Normal appearance of both cavernous sinuses and internal carotid vessels. No parasellar lesions detected.

" Normal appearance of the supratentorial ventricles with no dilatation or deformity.

" No midline shift

" Normal gray-white matter interface with no areas of abnormal signal intensity No evidences of mass lesions.

" No gross vascular abnormality.

OPINION:

Partially empty sella, for clinical and lab correlation.



Much Obligated Yours,



Report

Dr. Leila Hamid
Medical Center



مركز
د. ليلى حامد - الطبي

معيز الشمالي - شارع السلام بنالية رقم ٨٠ شارع ٩٩٠ المنطقة ٥٣ هاتف: ٤٤٨١٧٦٥١ - ٤٤٨١٧٦٥٢ فاكس: ٤٤٨١٧٦٩٦
Al Salam Street - North Muaitheer Building No. 80 Street 990, Zone 53,
Tel.: 44817651 - 44817652 Fax: 44812796 Mobile: 55868523 - 55341474 E-mail: dr.leilamedcenter@gmail.com

OBSTETRIC RECORD

File No.: 008241

Nationality: JOR

NAME: NESREEN ABDULHANI KHALID

AGE: 40yrs PROFESSION: Housewife

HUSBAND'S NAME: Mohammed Salih Alshahwani

ADDRESS: Bani Hajar TEL: 55316668

DATE OF MARRIAGE: 14yrs

BLOOD GROUP: O Rh: +

L.N.M.P.: 24-12-2017 E.D.D.:

PAST MEDICAL HISTORY

HYPERTENSION: / DIABETES: Fath

ASTHMA: / TOXOPLASMOSIS: /

DRUG ALLERGIES: /

OTHERS: SLE on Rx Controlled

OBSTETRIC HISTORY

G VII P IV ABORT. III ECT.

Years	PREGN.	LABOUR	OUTCOME
04			♀ 3.2
08	Normal	NVD	♂ 3.3
10	Abortion	3/12	Complete
10	Normal	NVD	♀ 3.5
11	Abortion	3/12	Complete
16	Normal	NVD	♀ 3.7
17	Abortion	2/12	Complete

4cm
In Embryo
m 1/5 Jan
DD 1/10/18
Live 2
Post well placenta
9yrs N-T
DD 29/9/18
ble active
cigar past
GA 19wk
DD 2/10/18
fetuses
DD 1/10/18
y. HPI
Anenlis



MEDICAL REFERRAL LETTER

To : W.H - Emergency

From : Dr. Leila Hamid Medical Center

Mrs. Nasreen . Khalid . Abdul Ghane

is G VIII P IV Abortion III

Pregnant 14 weeks.

Pregnancy ☐ Normal
☒ High risk - G D

- Hypertension

- Others SLE 4 NT border line
upper limit + UTI

Referred :

☐ For Booking to OPD

☒ To E R To be seen in this week to excluded anomaly +

Referred By:



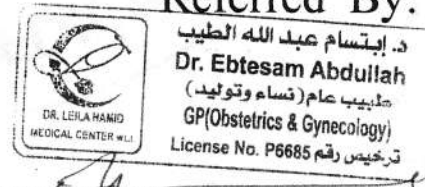

Doctor

Date:

31 MAR 2018



MEDICAL REFERRAL LETTER

To : W-H. O.P.D

From : Dr. Leila Hamid Medical Center

Mrs. Nazeera Abdulghani Khalid

is G VIII P IV Abortion III

Pregnant 6 weeks.

Pregnancy ☐ Normal
☒ High risk - G D
- Hypertension
- Others SLE

Referred :

☒ For Booking to OPD For kind care of
☐ To E R management high Risk
pregnancy

Referred By:



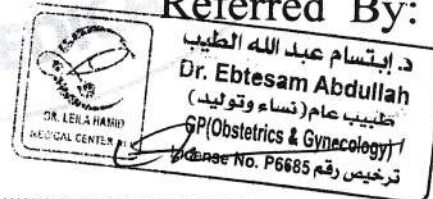

Doctor

Date:

05 FEB 2018

بِسْمِ اللَّهِ الرَّحْمَنِ الرَّحِيمِ

LEILA H. MEDICAL CENTRE WLL



مركز د. ليلي حامد الطبي ذ.م.م

MEDICAL REFERRAL LETTER

To : Women's Hospital E.R

From : Dr. Leila Hamid Medical Center

Mrs. Nesreen Abdulghani Khalid

is G VII P IV Abortion I
Pregnant 19+ weeks.

Pregnancy

☐
☒

Normal

High risk

- G D

- Hypertension

- Others SLE + Brighted

Referred :

☐

For Booking to OPD

☒

To E R

for kind care
amanah



بِسْمِ اللَّهِ الرَّحْمَنِ الرَّحِيمِ
Dr. Ebtessam Abdullahi
طبيب عام (نساء وتوليد)
GP (Obstetrics & Gynecology)
رخصة رقم (6685) License No.

Referred By:

Doctor

Ebtessam Abdullahi

Date: 08 JUL 2017



MEDICAL REFERRAL LETTER

To : W-H- O-P-D

From : Dr. Leila Hamid Medical Center

Mrs. Nesreen Abdul Gani khahid

is G VI P VI Abortion VI

Pregnant 8 weeks.

Pregnancy ☐ Normal
☐ Low Risk
☒ High risk - G D

- Hypertension

- Others SLE + asthmatic
& 2 abortion betw

Referred :

☐ For Booking to OPD

☒ To E R to be seen in high risk unit

Referred By:



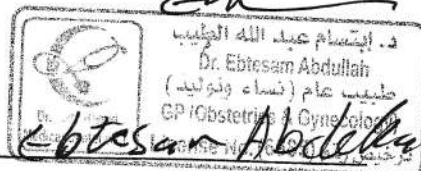

Doctor

Date : 01 MAR 2016



MEDICAL REFERRAL LETTER

To : Women's Hospital ER

From : Dr. Leila Hamid Medical Center

Mrs. Nesreen Abdulghani Khalid

is G VII P IV Abortion I

Pregnant 5 weeks.

Pregnancy ☐ Normal ☒ High risk - G D

- Hypertension

- Others high risk
SLE on Rx

Referred :

☐ For Booking to OPD

☒ To E R for kind care + manage



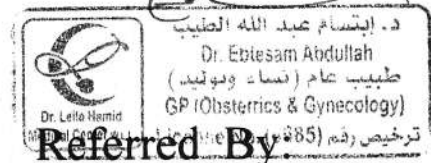

Referred By

Doctor Ebtisam Abdullah

Date: 07 JUN 2017

MEDICAL REFERRAL LETTER

To : W-H E-R

From : Dr. Leila Hamid Medical Center

Mrs. Nesreen Abdulghani khahid

is G V P III Abortion II

Pregnant 13 weeks.

Pregnancy ☐ Normal
☒ High risk - G D

- Hypertension

- Others SLC +

Referred : Gastritis

☐ For Booking to OPD

☒ To E R For kind care + manage

Referred By:

Doctor Eblesan Abdullah

Date: 05 APR 2016



Nesreen

GLU NEGATIVE
BIL NEGATIVE
KET NEGATIVE
SGT 1.2
RBC NEGATIVE
WBC 5
PRO NEGATIVE
URO 2 E.O.U./2L
WIT NEGATIVE
LEU NEGATIVE

NIT NEGATIVE
LEU NEGATIVE

Operator 1
Test number 0028
Color Yellow
Clarity Slightly Cloudy

GLU Negative
BIL Negative
KET Negative

44417MM8
24/01/15 GE +
10:54:29
C36

NESREEN ABDULGHANI
008241



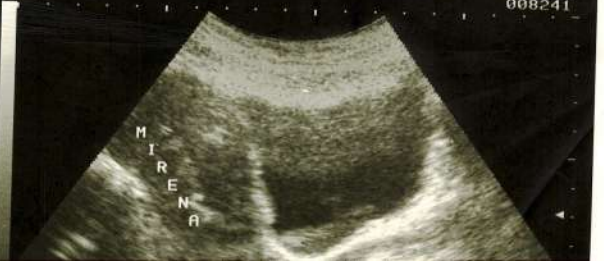

DR. LEILA H. MEDICAL CENTER W.L.L

Tel. 44817651/ 44817652 - Fax: 44812796

Al Salam Street - North Muaither

Villa No.: 80 & 82



مركز د. ليلى حامد الطبي د.م.م.

تليفون: ٤٤٨١٧٦٥١ / ٤٤٨١٧٦٥٢ - فاكس: ٤٤٨١٢٧٩٦

شارع السلام - معيذر الشمالي

فيلا رقم: ٨٠ و ٨٢

وصفة طبية Prescription

Nº

13 SEP 2023

Date: التاريخ:

Patient's name: Nesreen Abdulghani: اسم المريض:

File No.: 008241: رقم الملف:

Age: 44 ys: العمر: 44 years

Rx

Gynofit Moisturising gel
1x1x6cl.

Doctor's signature:

Email: dr.leilamedcenter@gmail.com

Mobile: 55868523

DR. LEILA H. MEDICAL CENTER W.L.L

Tel. 44817651/ 44817652 - Fax: 44812796

Al Salam Street - North Muaither

Villa No.: 80 & 82



مركز د. ليلى حامد الطبي ذ.م.م.

تليفون: ٤٤٨١٧٦٥١ / ٤٤٨١٧٦٥٢ - فاكس: ٤٤٨١٢٧٩٦

شارع السلام - معيذر الشمالي

فيلا رقم: ٨٠ و ٨٢

وصفة طبية Prescription

No

Date: 11 JAN 2023 التاريخ:

Patient's name: Nesreen Abdulganis اسم المريض:

File No.: 008241 رقم الملف:

Age: 44y العمر: 44y - 44y

Rx

Gynofit Moisturizing gel
1x1 x6d.

Doctor's signature: _____

Email: dr.leilamedcenter@gmail.com

Mobile: 55868523

DR. LEILA H. MEDICAL CENTER W.L.L

Tel. 44817651/ 44817652 - Fax: 44812796

Al Salam Street - North Muaither

Villa No.: 80 & 82



مركز د. ليلي حامد الطبي د.م.م.

تليفون: ٤٤٨١٧٦٥١/٤٤٨١٧٦٥٢ - فاكس: ٤٤٨١٢٧٩٦

شارع السلام - معيذر الشمالي

فيلا رقم: ٨٠ و ٨٢

وصفة طبية Prescription

No

Date: 11-4-23 FACE HAIR REMOVAL CYANIDE (18mm) التاريخ: 19-09-21 ALEX PM 40

Patient's name: NESREEN TABOULHANI اسم المريض:

File No.: 008241 RZ 1-5 رقم الملف:

Age: 36 العمر:

18-5-23 BIKINI HAIR REMOVAL (CYANIDE) 18mm

Rx

F 6
FUICIDIN CREAM BID x 5 DAYS
6: 500

11-6-23 FACE HAIR REMOVAL CYANIDE (18mm)

ALEX PM 40

11

RZ 1-5

17-8-23 FACE HAIR REMOVAL CYANIDE (18mm)

ALEX PM 40

5: 10

RZ 1-5

18-5-23 BIKINI HAIR REMOVAL (CYANIDE) 18mm

1-6

Doctor's signature:

Email: dr.leilamedcenter@gmail.com

Mobile: 55868523

DR. LEILA H. MEDICAL CENTER W.L.L

Tel. 44817651/ 44817652 - Fax: 44812796

Al Salam Street - North Muaither

Villa No.: 80 & 82



مركز د. ليلي حامد الطبي د.م.م.

تليفون: ٤٤٨١٧٦٥١ / ٤٤٨١٧٦٥٢ - فاكس: ٤٤٨١٢٧٩٦

شارع السلام - معيذر الشمالي

فيلا رقم: ٨٠ و ٨٢

وصفة طبية Prescription

Nº

Date: 19 SEP 2021 التاريخ:

Patient's name: Nazeera Abdulghani اسم المريض:

File No.: 008241 رقم الملف:

Age: 39yrs العمر: 39yrs

Rx

Lomoxin vag. ovals 100mg
today & after 1wk

Doctor's signature:

Email: dr.leilamedcenter@gmail.com

Mobile: 55868523

DR. LEILA H. MEDICAL CENTER W.L.L

Tel. 44817651/ 44817652 - Fax: 44812796

Al Salam Street - North Muaither

Villa No.: 80 & 82



مركز د. ليلي حامد الطبي د.م.م.

تليفون: ٤٤٨١٧٦٥١ / ٤٤٨١٧٦٥٢ - فاكس: ٤٤٨١٢٧٩٦

شارع السلام - معيذر الشمالي

فيلا رقم: ٨٠ و ٨٢

وصفة طبية Prescription

No

Date: 11-01-07 : التاريخ

Patient's name: Alesreen Abdulghani : اسم المريض

File No.: 008241 : رقم الملف

Age: 38 yrs : العمر

Rx

Fucidin cream BID for 5 days

Doctor's signature: _____

Email: dr.leilamedcenter@gmail.com

Mobile: 55868523

DR. LEILA H. MEDICAL CENTER W.L.L

Tel. 44817651/ 44817652 - Fax: 44812796

Al Salam Street - North Muaither

Villa No.: 80 & 82



مركز د. ليلى حامد الطبي د.م.م.

تليفون: ٤٤٨١٧٦٥١ / ٤٤٨١٧٦٥٢ - فاكس: ٤٤٨١٢٧٩٦

شارع السلام - معيذر الشمالي

فيلا رقم: ٨٠ و ٨٢

وصفة طبية Prescription

Nº

Date: 22.09.20 التاريخ:

Patient's name: Nesreen Abdulghani اسم المريض:

File No.: 008241 رقم الملف:

Age: العمر:

Rx

calmusan 10mg BID for 5 days

Doctor's signature:

Email: dr.leilamedcenter@gmail.com

Mobile: 55868523