

PRIVATE CLINIC

DR. LEILA HAMID HASSAN

File No 6038
007927

GYNAECOLOGICAL SHEET

Nationality : Q

NAME Jawaher Hamad Almarri AGE 22 years
OCCUPATION Student MARRITAL STATE 5 months
PARITY 0+0 20 c/s 224 FT
ADRESS mezzan TEL 48014535
55067770
SYMPTOMS : Body aches, full breasts
No P.S

MEDICAL HISTORY allergic to body P.H. Nm F.H. Nm
creams

MENSTRUAL HISTORY :

Menarche 13 L.M.P. 2/8/2002
Menstrual Habits regular monthly & lasts for 6-7 days
Menstrual Symptoms Menopause

EXAMINATION

GENERAL EXAM. Ht 155 Wt. 60.5 BMI Bp 107/70
normal build.

Chest, C.V.S. NA

Abd NA

Breasts full & tense

PELVIC EXAM. :

Speculum Exam.

Bimanual Exam. not done

Rectal Exam.

INVESTIGATIONS REQUESTED U/S T.V. G/S 23mm 6+ wks
CRL 9mm 47+1 viable fetus

DIAGNOSIS 6+ wks pregnant + EDD 9/8/03

PLAN OF MANAGEMENT

DATE	FOLLOW UP	COMMENTS	NEXT VISIT
26/2 ble	Parp Smear 1/2 plate m=		
	Albosthyl vaginal pessaries		
	Azithromycin Caps		
	to repeat Smear 6/10		
	1/2 for S/E		
27.7.11	N.V.D. 2/7/11	3.4kg. ♀	
20/80	now P3 P3+2.	2g 18	
80.5kg	2nd o 2006		
	Used medical x31.27 Dr omer		
	Aspirin		
	to check episiotomy		
	Lactates + 14 bottles 1 day		
	Uls RUF uterus. 9 x 4 cm		
	ovaries: normal		
	S/E = P.V.		
	Small tear. opened perineal		
	rectovaginal + e-wide vagina		
	still bleeding		
	Cx head Ray		
	for repair		
12.10.14	P.C.S. on 06.11.14	♀ 3.75kg 18 39	
BS. 4kg	not Lactating all NVD except the last		
120/70	one C/S due to major post- Repair		
	clo v. discharge mild staining & blood (brown)		
	one uls uteri Normal		
	Refused S/E + V-E		
	Albosthyl v. pessaries		
	Yasmina Coc Pill given		
			2 wks

DATE	FOLLOW UP	NEXT VISIT
30/9/23 110/70	for loop removal Lump = 22/9/23 trials of IVF on 6 — No preg Wants ♂ baby program pallor ++ Loop removal postponed c.i.t. 3/11/23	3/11/23
3/11/23	might come today night for loop removal hll a complete of the program	
30.1.24 110/80 69.6/kg 36.6°C 78b/min 20b/min	Lump 9/1/24 Wants Gyne check up + to detect ovaries if has Ulls advised not of benefit to her, still wants to do it SIE & PV... clean vagine & cx of multi healthy looking No. 12 removed. smoothly Pap smear & HUS taken S. progesterone instead of Ulls advised Duphaston — for premenstrual spotting	D ₂
31-1-24 tele	S. progesterone 0.5 ng/ml = Low for D ₂ for 1x1 T-V Ulls D ₈	
3/2/24	husband will travel for 1/12 HUS — staph aureus + Candida Pap smear: Neg	D ₂ 1/12

Name : Jawaher HamadFile Number : 007927

Date	Cycle Day	Drugs	Endo.	Right Ovary	Left Ovary
3-10-23 69.2 110/80	22-9-23 D12	—	GA 6mm	not seen	ovine follicle 20mm

Notes:

Name : Jawaher Hamad Almarri
Lab. No. : 33246014
Contract. : Dr. Layla Bashir
Patient No. : 2160-007927
File No. :

Sample Date : 30/01/2024 18:10 PM
Report Date : 01/02/2024 19:03 PM

this sample was collected outside lab

Branch : Qatar Waab Age : 150 Year Sex : Female
Microbiology Unit

Vaginal Swab Examination C/S

Test	Result
Vaginal Discharge Examination	
Gram Stain	Few large gram positive bacilli; Many curved gram variable bacilli; Yeast cells present; Few gram positive cocci in single and clusters; some epithelial cells
WBCs/ LPF	Some

Isolation Organisms:

(1) Staphylococcus aureus

Modifier : heavy growth

(2) Candida spp

Modifier : LIGHT GROWTH

Antibiotics	(1)Staphylococcus aureus	(2)Candida spp
Benzylpenicillin	R	
Oxacillin	S	
Gentamicin	S	
Ciprofloxacin	S	
Levofloxacin	S	
Moxifloxacin	S	
Erythromycin	S	
Clindamycin	S	
Quinupristin/Dalfopristin	S	
Linezolid	S	
Vancomycin	S	
Tetracycline	S	
Tigecycline	S	
Rifampin	S	
Trimethoprim sulfamethoxazole	S	
Amoxicillin-clavulanic acid	S	
Ampicillin-sulbactam	S	
Piperacillin-tazobactam	S	
Cloxacillin	S	

Name : Jawaher Hamad Almarri
Lab. No. : 33246014
Contract. : Dr. Layla Bashir
Patient No. : 2160-007927
File No. :

Sample Date : 30/01/2024 18:10 PM
Report Date : 01/02/2024 19:03 PM

this sample was collected outside lab

Branch : Qatar Waab **Age** : 150 Year **Sex** : Female

Microbiology Unit

Vaginal Swab Examination C/S

Antibiotics	(1)Staphylococcus aureus	(2)Candida spp
Cefaclor	S	
Cefazolin	S	
Cefonicid	S	
Cefprozil	S	
Cefuroxime	S	
cefopodoxime	S	
Cefoperazone	S	
Cefotaxime	S	
Ceftazidime	S	
Cefotetan	S	
Cefdinir	S	
Ceftizoxime	S	
Ceftriaxone	S	
Cefepime	S	
Doripenem	S	
Imipenem	S	
Meropenem	S	
Doxycycline	S	
-		-
Azithromycin	S	
Clarithromycin	S	

P:Pos;-:N:NegS:SensitiveI:IntermediateR:Resistant

Vaginal smear and culture was suggestive of Candidiasis
Candida spp.: Antimycotic treatment is recommended.

Vaginal smear and culture was suggestive of Aerobic Vaginitis.

Assessment of Gram stain is based on Nugent Scoring System
Nugent Score = 4, which is considered indeterminate for Bacterial Vaginosis. Vaginal smear gram stain shows altered vaginal flora.

Please correlate clinically.

Bacterial Identification and Antimicrobial Susceptibility Test were performed on Vitek2Compact Advance Expert System (AES).

**Pap Smear Report**

Patient Name : JAWAHER HAMAD TALIB HINZAB Age : 42 Years
File No. : 67317 Gender : Female
Visit No. : ALZ187705 Identify Type : 28163401875
Report No. : 24013053 Sample Date : 30/01/2024
Ref by Doctor : Leila Hamid Result Date : 31/01/2024

Liquid-based preparation PAP Smear**Cytological Number: PAP 24/013053**

Test requested	:	Cervical smear in liquid fixation.
Clinical information	:	LMP 09/01/2024.
Adequacy	:	Satisfactory for evaluation.
Microscopy	:	- The squamous cells are superficial and intermediate. - No inflammatory, few neutrophils. - Negative for: trichomonas vaginalis, actinomyces spp, candida albicans and herpes simplex virus. - Few normal endocervical glandular cells. - No endometrial cells. - No atypical changes.
Diagnosis	:	Negative for intraepithelial lesion or malignancy. Within Normal.
Recommendation	:	No further action is recommended.

Lab Doctor: Dr. Maha Kotrob / P12783

Dr. Maha Fares Kotrob
Laboratory
Medicine/Anatomic Pathology
License No P12783



GULF LABORATORY & RADIOLOGY

Laboratory Tests | CT Scan | MRI | Ultrasound | X-Ray

Laboratory complies with external Q. C. program (EQAS - USA & RIQAS - UK)



مختبر وأشعة الخليج

تحاليل طبية | الأشعة المقطعية | الرنين المغناطيسي | موجات صوتية | أشعة

المختبر يطبق معايير الجودة الدولية الأمريكية والبريطانية

Pap Smear Report

Patient Name : JAWAHER HAMAD TALIB HINZAB

Age : 42 Years

File No. : 67317

Gender : Female

Visit No. : ALZ187705

Identify Type : 28163401875

Report No. : 24013053

Sample Date : 30/01/2024

Ref by Doctor : Leila Hamid

Result Date : 31/01/2024



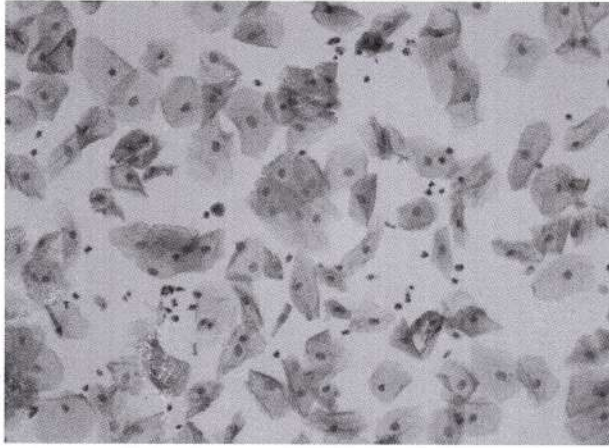

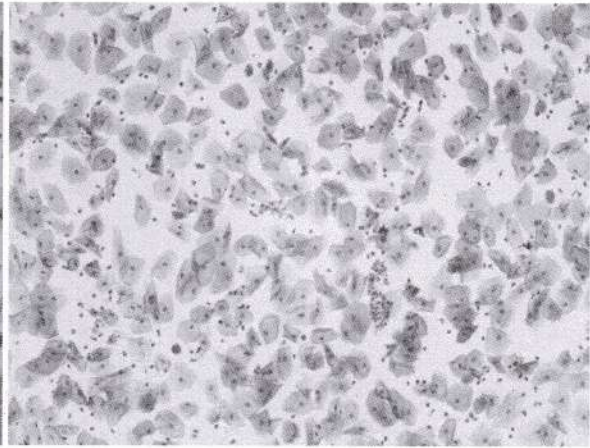

Note: All slides are kept for 5 years after the date of reporting.

Lab Doctor: Dr. Maha Kotrob / P12783

Dr. Maha Fares Kotrob
Laboratory
Medicine/Anatomic Pathology
License No P12783



Our Location



Our Location

Name : Jawaher Hamad Almarri
Lab. No. : 33246014
Contract. : Dr. Layla Bashir
Patient No. : 2160-007927
File No. :

Sample Date : 30/01/2024 18:10 PM
Report Date : 30/01/2024 19:12 PM

this sample was collected outside lab

Branch : Qatar Waab Age : 150 Year Sex : Female

Chemistry Unit

Test	Result	Unit	Ref. Range
Progesterone	< 0.5	ng/mL	Normal Menstruating Females: Follicular Phase < 0.1 - 0.3 Luteal Phase 1.2 - 15.9* Postmenopausal Females: < 0.1 - 0.2 Pregnant Females: First Trimester 2.8 - 147.3 Second Trimester 22.5 - 95.3 Third Trimester 27.9 - 242.5

Reviewed By:


Dr. Hisham El-Banawy
Anatomical & Clinical Pathology
License No. 3403

Dr. Hisham El-banawy
Consultant

Annab Laboratories & Radiology

Tel. : 4373880 - 4373881 - Fax : 4357916

P.O.Box : 17013

DOHA - QATAR

**مختبرات وأشعة عناب**

تليفون : ٤٣٧٣٨٨٠ - ٤٣٧٣٨٨١ - فاكس : ٤٣٥٧٩١٦

الدوحة - قطر

ص.ب : ١٧٠١٣

6038

PATIENT'S NAME: JAWAHER HAMAD AL MARRI. (25 Yrs/ Female)
REF NO: --
REPORT NO.: 22798
REFERRED BY: Dr. LEILA H. H. BASHIR.
DATE: 24/ 03/ 2005

CYTOLOGY
PAP SMEAR**Clinical Detail**

Check up.

Specimen Adequacy

Cervical Smear: Satisfactory for cytology.

Result

Negative for intraepithelial lesion or malignancy.
Reactive cellular changes associated with inflammation.
Inflammatory infiltrate of mild to moderate degree.

Remark

Many of the epithelial cells show extensive karyolysis and cell degeneration which results in numerous bare nuclei and cytoplasmic debris in the background.

Dr. MANAL A.I. EL-SHEIKH
M.D. Clinical Pathology.



Date

21 MAR 2005

تاريخ

REQUEST
FOR THE VAGINAL EXFOLIATIVE CYTOLOGY
EXAMINATION

Inquiry to be Filled :-

1- Name and age of the patient

Owaini Hamud Al Mani 24

2- Date of the last menstruation

19/3/05

3- Duration of menstrual cycle (frequency)

5/30

4- Information about gynecological operations or treatment with
X-ray

Nm

Routine Exam -> yellowish discharge
mild ectopy - bled on touch

5- Most important details about present illness .

Nm

6- Information about therapy or hormonal therapy .

Nm

7- Reason for taking the smears for cytology examination .

check up

أبلى حامد حسن بشير
مختبر أمراض نسائية وتوليد
رقم ١٣٢



QCHP
المجلس القطري للتحسينات الصحية
Qatar Council for Healthcare Practitioners



"e-Jaza" – "Sick Leave" "إجازة - "إجازة مرضية"

Dr. LEILA H MEDICAL CENTER

Ref No. : 1890261

Date : Feb 19, 2017

Patient Details

بيانات المريض

QID / Passport No.

28163401875

رقم البطاقة الشخصية/ جواز السفر

Name

JAWAHER HAMAD T H HINZAB

الاسم

Place of Work

الهيئة العامة للتقاعد والتأمينات الاجتماعية

مكان العمل

Primary Diagnosis :

التشخيص المبدئي:

GYNAE CHECK UP.

Unfit For (1) day(s)

غير لائق لمدة (1) يوم/ايام

From 19/02/2017 to 19/02/2017

من 19/02/2017 إلى 19/02/2017

Practioner Details

بيانات الممارس

Name

Wafaa Mohamed Abdelmagid Moustafa

الاسم

Licence No.

3800

رقم الترخيص الطبي

Scope of Practice

General Practitioner(Obstetrics & gynecology)

نطاق العمل



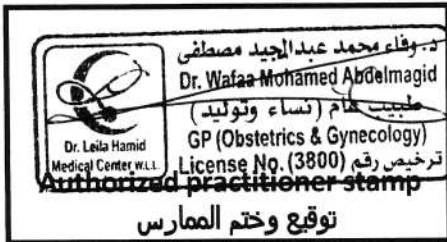

Notes

- Certificate is valid only if it is signed and stamped by the concerned healthcare practitioner and facility
- Certificate is invalid if any corrections are made, Please scan QR Code for checking details.
- Certificate is issued at patient's request.
- Certificate must be submitted to patient's organization within 7 days.
- Document number (QID/Passport no.) should correspond to the patient
- Residents and nationals should provide a QID no. otherwise sick leave is invalid.

ID:

Jawaher

5 11:22

CLARITY:

COLOR: LT. YELLOW

GLU NEGATIVE

BIL NEGATIVE

KET NEGATIVE

SG 1.020

BLO NEGATIVE

PH 5.5

PRO NEGATIVE

URO 0.2 E.U./dL

NIT NEGATIVE

LEU* SMALL

PRO NEGATIVE

URO 0.2 E.U./dL

NIT NEGATIVE

LEU* TRACE

Qscape N/ab

DR. LEILA HAMED CENTER

19 FEB 2017 10:05:23a

ALMARRI JAWAHER HAMAD ID:007927

19 FEB 2017 10:05:08

B RES-L G MAX
D 68mm XV 9
PRC 11/1/2 PRS 5
PST 0 C 1

3 9
ENDO VAGI EC1123



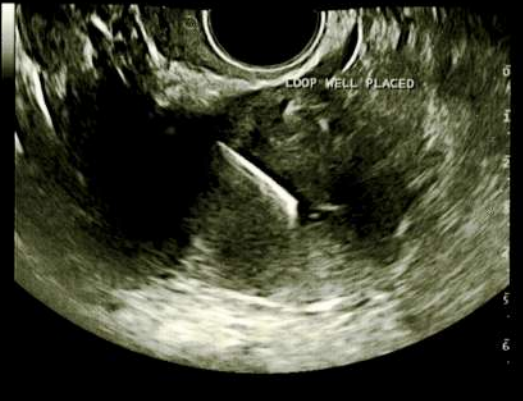

1: C&A 2: VLM 3: HR 4: VEL 5: A/B 6: Ft 7: EDD 8: EFW 9: HIP 0: NXT

650 DR54 D150
1: GS 2: CRL 3: BPD 4: HC 5: AC 6: FL 7: BD 8: TAD 9: OFD 0: NXT

654 DR54 D150
1: C&A 2: VLM 3: HR 4: VEL 5: A/B 6: Ft 7: EDD 8: EFW 9: HIP 0: NXT

DR. LEILA H. MEDICAL CENTER W.L.L

Tel. 44817651/ 44817652 - Fax: 44812796
Al Salam Street - North Muaither
Villa No.: 80 & 82



مركز د. ليلي حامد الطبي د.م.م.

تليفون: ٤٤٨١٧٦٥١ / ٤٤٨١٧٦٥٢ - فاكس: ٤٤٨١٢٧٩٦
شارع السلام - معيذر الشمالي
فيلا رقم: ٨٠ و ٨٢

وصفة طبية Prescription

No

Date: 03 FEB 2024 التاريخ:
Patient's name: Jawahri Hamad اسم المريض:
File No.: 007927 رقم الملف:
Age: 42 yr. العمر: 42 years

Rx

clindamycin 150 mg

كبسولة ١٥٠ ملج
أصبح

Doctor's signature:

Email: dr.leilamedcenter@gmail.com
Mobile: 55868523

DR. LEILA H. MEDICAL CENTER W.L.L

Tel. 44817651/ 44817652 - Fax: 44812796
Al Salam Street - North Muaither
Villa No.: 80 & 82



مركز د. ليلى حامد الطبي د.م.م.

تليفون: ٤٤٨١٧٦٥١ / ٤٤٨١٧٦٥٢ - فاكس: ٤٤٨١٢٧٩٦
شارع السلام - معيذر الشمالي
فيلا رقم: ٨٠ و ٨٢

وصفة طبية Prescription

Nº

التاريخ: 30 JAN 2024

إسم المريض: Tahani, Hani A. H.

رقم الملف: 6038

العمر: 24 years / irregular cycle

Rx

Duphaston tabs 10-14

حب ١٠-١٤

أسبوع

Doctor's signature:

Email: dr.leilamedcenter@gmail.com
Mobile: 55868523