



File No.: 038377

Nationality: Sud

GYNAECOLOGICAL SHEET

DR. LEILA HAMID MEDICAL CENTER

File No: 038377

NAME: EBTIHAL SALAH MUSA

ID NO: 28473601229 SEX: FEMALE

MOB: 74768149 ADDRESS: BIN MAHMOU

Age: 39 yrs

Marital Status: 7 years

Spouse's Name: Loai yousef mohammed

Home Phone:

Residence Phone:

SYMPTOMS:

wants to check her Perineum
NVD 6/12/23 @ Episiotomy - she already
has FGM.

Medical History: Hypothyroidism not on H P.H. N/A Signed F.H. DM+HTN
Both Present

MENSTRUAL HISTORY:

Menarche: 14 Y-S L.N.M.P
Menstrual Habits: monthly coming - 6 days
Menstrual Symptoms: N/A Signed Menopause:
Parity: P 2 Abortion 0 Ectopic LCB 6-12-23



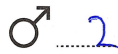

EXAMINATION

General Examination: Ht. 162 cm Wt. 70.8 Kg BMI Kg/m² Bp 120/80 mm Hg 36.4°
Well - Cooperative 84mm 18mm

Chest, C.V.S. NAD

Abdomen: NAD

Breasts: Lactating - NO tenderness

PELVIC EXAMINATION:

Speculum Exam. wife Intuitus; short perineum; cystocele &
Bimanual Exam. Rectocele & ca & big ectopy.
Rectal Exam. Sudanese circumcision short

Investigation Requested:

Diagnosis:

Postnatal checkup mild cysto rectocele.

Plan of Management:

Reassured & convinced not to accept
suture now

Next Appointment: