

**OUTPATIENT ASSESSMENT FORM**

DATE: 14-10-2017 TIME: 12=40PM

File No.:

017686

Name: Aljazi Salem Saeed Alaswad Age: 32yrs
 Occupation: Employee LCB Marital Sate: 10yrs
 ID. No: 28463400018 Husband's Name: Saeed Mohammed Alaswad
 Address: Rayyan Mobile No: 50223311 Residence Phone:

Pulse	BP	Tempreture	Respiratory Rate:	Weight Height	Pain Score	Head Circum (Pedia)	Nurse ID / Signature

Presenting complain and duration:

For hair removal thigh
 Regumination face
 Bp: ii

History of Present Illness:

No complains of illness

Allergies: ☐ Medication ☒ No ☐ Yes ☐ Food ☒ No ☐ Yes

Others If Yes, Specify:

Past History (Medical / Surgical / Psychological): ☐ No ☐ Yes If Yes Specify

Lazr in ahr clinic

Review of Systems: ☐ Not Significant ☐ Significant Specify:Family History: ☐ No ☐ Yes If Yes SpecifyCurrent Medications: ☐ No ☐ Yes If Yes Specify

1. 4. 7.



DR. LEILA HAMID HASSAN

File No.: 017686

Nationality: Q

GYNAECOLOGICAL SHEET

Name: Aljazi Salem Saeed Alaswad Age: 32 yrs
Occupation: Employee Marital Status: 10 yrs
ID. No: 28463400018 Husband's Name: Saeed Mohammed Alaswad
Address: Rayyam Mobile Phone: 50223311 Residence Phone:

SYMPTOMS:

want to check episiotomy

Medical History: non P.H. non F.H. non

MENSTRUAL HISTORY:

Menarche: 12 yrs L.N.M.P.
Menstrual Habits: regular
Menstrual Symptoms: 28 days
Parity: P 6 Abortion 1/0 Ectopic LCB 20/7/17

♀ 1 ♂ 5

EXAMINATION

General Examination: Ht. 161 cm Wt. 63.7 Kg BMI Kg/m² Bp 110/70 mm Hg

Chest, C.V.S. free Look pale, slim

Abdomen: lax

Breasts: breast feeding

PELVIC EXAMINATION:

Speculum Exam. wide on fire / S/F A P V
Bimanual Exam. moderate
Rectal Exam. rectocele
Investigation Requested: mid / morbidly chd

Diagnosis: for repair, Rectocele

Plan of Management: refer to dr. tala, CBC

Next Appointment:

DATE	FOLLOW UP	NEXT VISIT
15-10-17 65.6 110/70	̄ op 55 days was out of the country in SRY at Pr. pennea nice vee in an elevat. near Hfmen mg out 11 - iterated very well + granular at 100 in threads C-V. Carleton	dash
5-11-17	Face / Refjuvenation + high hair removal Bikini / Spectra Lazer 	
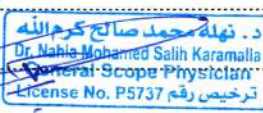

09.12.21	Face Refjuvenation Spectra Lazer 	

3-1-22 69.4kg 100/70	L M p=16/12/21 clo Prolonged period on + off since 16/12/21 untill Nov Hlo post coital bleeding Came for pap + u/s T-rals Artery ET 15mm + Rt ovarian cyst 4-6 X 4cm Nm Lt ovary fcd (+ve) Pap smear taken S/E cx → erosion easy bleeding (with touch w/SM vagina w/stock to cele- Pap taken - 	
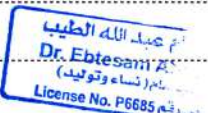

08.01.22	Pap smear * No evidence of dysplasia/malignancy	

[illegible]

TEST RESULT REPORT

Patient Name : Ms. ALJAZI SALEM S M AL- ASWAD
Age/Gender : 37 Y / Female Qatar ID : 28463400018
Sample Collected : At Clinic
Ref By Clinic : Dr. Leila H Medical Center
Ref By Doctor : Dr. Ebetsam Abdellah Eltayib Elsheitkh

Accession No : 030216642
Patient UID : MHLQC174865
Entrance Date : 03-01-2022 16:52
Exit Date : 06-01-2022 15:39
Ext.Ref.Num : 017686

HISTOPATHOLOGY



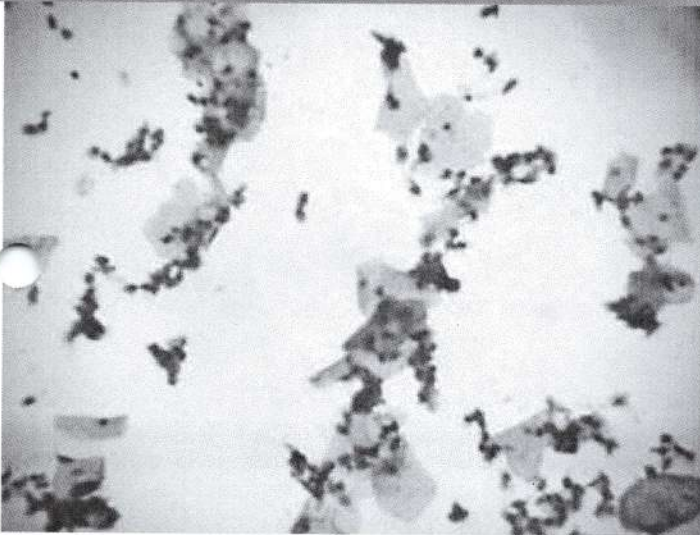

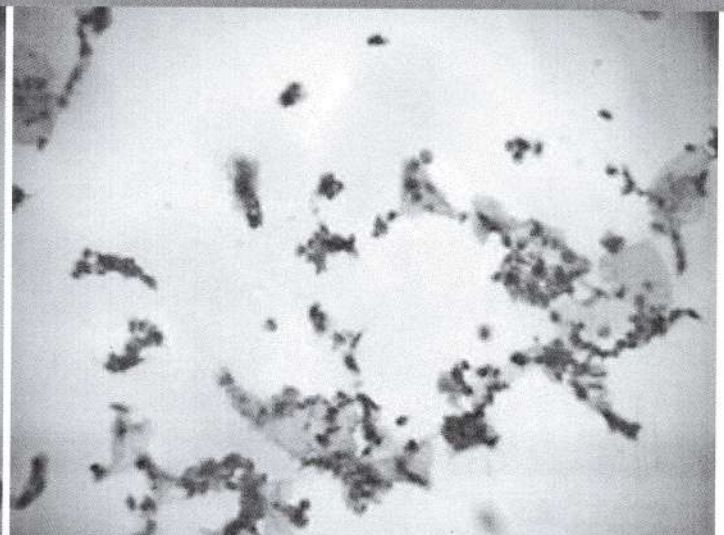

Interpretation:

Reactive cellular changes associated with acute and chronic inflammation.
Negative for intraepithelial lesion/malignancy.

Epithelial Cell abnormality:

Squamous cell - No abnormality detected.
Glandular cells - No abnormality detected.

Other malignant neoplasms:

abnormality detected.

Recommendations:

Features are suggestive of moderate chronic active cervicitis. No evidence of dysplasia/malignancy.

Cytology Number:

PAP 17/2022

Note: All slides are kept for 5 years after the date of reporting.



Printed On : 06-01-2022 16:01 Page 2 of 3

Disclaimer: All test results reported by us is performed using the internationally accredited testing equipment and standard procedures. All data and test results presented in the reported documents is the characteristics of the sample we have received and were analyzed and/or calculated at the specific point of time. Please correlate clinically before reaching to final conclusion. Report may vary depend on the technology. Value of two technologies are not comparable.

SIBENDU NANDA

A23615
Laboratory Technician

Dr. Regi Sukhmani
MBBS MD - Specialist (Laboratory
Medicine & Anatomic Pathology)
License No: P 5878

Dr. Regi Sukhmani
MBBS, MD
(MOPH-LS-P5878)
Specialist Histopathologist and
Cytopathologist

TEST RESULT REPORT

Patient Name : Ms. ALJAZI SALEM S M AL- ASWAD
Age/Gender : 37 Y / Female Qatar ID : 28463400018
Sample Collected : At Clinic
Ref By Clinic : Dr. Leila H Medical Center
Ref By Doctor : Dr. Ebetsam Abdellah Eltayib Elsheikh

Accession No : 030216642
Patient UID : MHLQC174865
Entrance Date : 03-01-2022 16:52
Exit Date : 06-01-2022 15:39
Ext.Ref.Num : 017686

HISTOPATHOLOGY

PAP Smear (Liquid Based Cytology)

Clinical Data:

- LMP: 16.12.21.
- Easy bleeding.
- Cervix: Erosion +.
- White discharge +.
- C/o Prolonged spotting.

Specimen Adequacy:

Satisfactory for evaluation.

Microscopic Findings:

Cellular smear shows scattered, groups and clusters of superficial and intermediate squamous cells admixed with a few endocervical cells and few squamous metaplastic cells. Acute and chronic inflammatory cells are seen in the background of red blood cells and proteinaceous cell debris. No dysplastic cells, malignant cells or granulomas seen. No evidence of bacterial vaginosis, Candida or Trichomonas noted.

Image Captured (Microscopic):



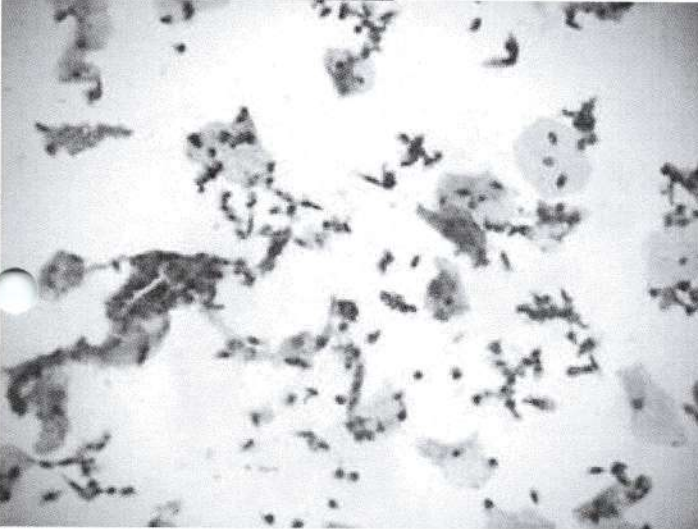

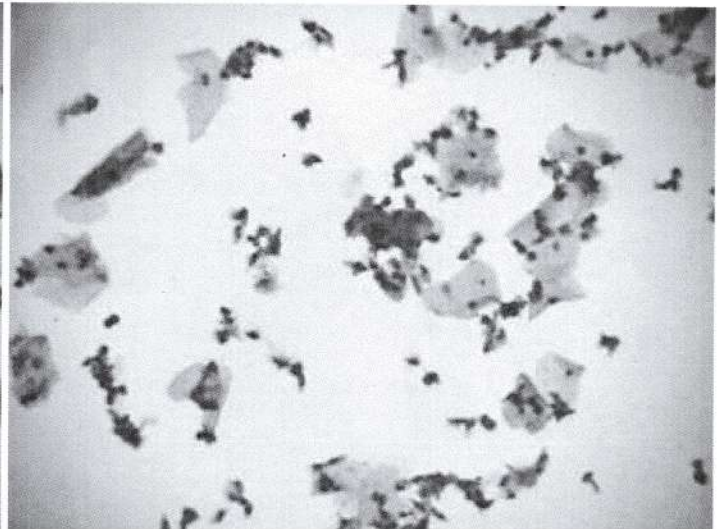

Printed On : 06-01-2022 16:01 Page 1 of 3

Disclaimer: All test results reported by us is performed using the internationally accredited testing equipment and standard procedures. All data and test results presented in the reported documents is the characteristics of the sample we have received and were analyzed and/or calculated at the specific point of time. Please correlate clinically before reaching to final conclusion. Report may vary depend on the technology. Value of two technologies are not comparable.



SIBENDU NANDA
A23615
Laboratory Technician



Dr. Regi Sukhmani
MBBS MD - Specialist (Laboratory
Medicine & Anatomic Pathology)
License No: P 5878

Dr. Regi Sukhmani
MBBS, MD
(MOPH-LS-P5878)
Specialist Histopathologist and
Cytopathologist

TEST RESULT REPORT

Patient Name : Ms. ALJAZI SALEM S M AL- ASWAD
Age/Gender : 37 Y / Female Qatar ID : 28463400018
Sample Collected : At Clinic
Ref By Clinic : Dr. Leila H Medical Center
Ref By Doctor : Dr. Ebetsam Abdellah Eltayib Elsheikh

Accession No : 030216642
Patient UID : MHLQC174865
Entrance Date : 03-01-2022 16:52
Exit Date : 06-01-2022 15:39
Ext.Ref.Num : 017686

HISTOPATHOLOGY

Disclaimer:

Pap Smear Cytology is a screening procedure. Collaboration of Cytopathologic findings with local examination and ancillary findings is recommended. 2001 Bethesda system. Combined HPV DNA testing with cytological examination (Pap smear) is proved to be more sensitive and improves the specificity in detecting cervical abnormalities and minimizes the need of invasive diagnostic procedures when compared to Pap test alone. The interim guidance was developed by American Society for Colposcopy and Cervical Pathology (ASCCP) and the Society of Gynecological Oncology (SGO).



----- End of Report -----



Printed On : 06-01-2022 16:01 Page 3 of 3

Disclaimer: All test results reported by us is performed using the internationally accredited testing equipment and standard procedures. All data and test results presented in the reported documents is the characteristics of the sample we have received and were analyzed and/or calculated at the specific point of time. Please correlate clinically before reaching to final conclusion. Report may vary depend on the technology, Value of two technologies are not comparable.



SIBENDU NANDA
A23615
Laboratory Technician



Dr. Regi Sukhmani
MBBS MD - Specialist (Laboratory
Medicine & Anatomic Pathology)
License No: P 5878

Dr. Regi Sukhmani
MBBS, MD
(MOPH-LS:-P5878)
Specialist Histopathologist and
Cytopathologist

Annab Laboratories & Radiology

Tel.: 4437 3880 / 4437 3881 - Fax: 4435 7916
Al Waab Street, Near Petrol Station, Villa No. 7
P.O.Box: 17043 - DOHA - QATAR



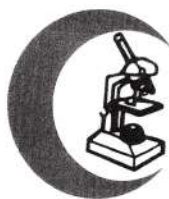

مختبرات وأشعة عنان

تليفون : ٤٤٣٧٣٨٨٠ / ٤٤٣٧٣٨٨١ - فاكس : ٤٤٣٥٧٩١٦
شارع الوعب : بالقرب من محطة البترول، فيلا رقم ٧
ص.ب: ١٧٠٤٣ - الدوحة - قطر

PATIENT'S NAME	ALJAZI SALEM	32	Yrs	Female
ID NO	--			
REF NO	017686			
REPORT NO	74985			
REFERRED BY	Dr. LEILA H.H.BASHIR			
DATE	15 08 2017			

HEMATOLOGY

RBC INDICES	RESULT	UNIT	NORMAL RANGE
RBC	4.27	$\times 10^6 / \text{ul}$	3.8- 4.8
Hemoglobin	10.9*	g/dl	12.0 -15.0
HCT (PCV)	34.0*	%	36- 46
MCV	80.0*	fl	83 - 101
MCH	25.7*	pg	27 - 32
MCHC	32.2	g/dl	31.5 - 35.5
WBC			
Total count	5.9	$\times 10^3 / \text{ul}$	4 - 10
Neutrophils	3.60	$\times 10^3 / \text{ul}$	3 - 7
Lymphocytes	1.90	$\times 10^3 / \text{ul}$	1 - 3
Differential count			
Neutrophils	59	%	40 - 75
Eosinophils	01	%	01 - 06
Basophils	00	%	00 - 01
Lymphocytes	33	%	20 - 45
Monocytes	07	%	02 - 10
Platelet count	366	$\times 10^3 / \text{ul}$	150 - 400

Peripheral smear

RBCs

WBCs

Platelets

Microcytic hypochromic cells.

Total count and differential within normal range.

Normal

LAB TECHNOLOGIST

LAB CONSULTANT



Micro Health
Laboratories
.....for precious life

Test Request

Form
International V-0.4

CYTOLOGY

accurate information is necessary for a valid interpretation | please (✓) boxes

Gynaecological - PAP SMEAR
Conventional / Liquid Based

Dr Ebtisam Abdullah

General Patient Information

Name | ALJAZI SALEM
Date of Birth | _____ Sex | F
Nationality | Q ID | _____
MRN / File No. | 017686 Ph No. | _____

Referred By

Doctor / Hospital / Clinic / Lab / Account Code | _____

Specimen Preparation

PAP Smear ☐ Liquid Based Cytology (LBC) ☐ Conventional Cytology

Instruments used for collection ☐ Cytobrush ☐ Broom ☐ Spatula ☐ Others

Smear Information

☐ Stained Smears ☒ Unstained Smears ☐ Wet fixed

No. of Slides _____

Exfoliative Cytology ☐ LBC Fluid ☐ PAP Smears ☐ Others

Source ☒ Cervix ☐ Endocervix ☐ Vagina ☐ Vulva

Clinical History

Previous PAP Smear history: ☐ No ☒ Normal ☐ Abnormal: _____

☐ Post-Partum - Weeks: _____ ☐ Pregnant - Weeks: _____ ☐ Cervix: Healthy /or _____

☐ Any Discharge Normal white ☐ Any Bleeding PV prolonged spotting (easy bleeding)

Menstrual History: ☐ LMP 16/12/21 ☐ Cycles: Regular / Irregular: _____ ☐ Menopausal _____

History: (if any) _____

Provisional Diagnosis: _____

Clinical Comments (if any) _____



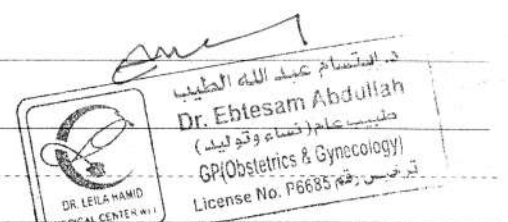

☐ Abnormal Bleeding ☐ Estrogen Therapy
☐ Cervical lesion ☐ Progesterone Therapy
☐ Contraceptive ☐ HPV vaccinated
☐ Hysterectomy ☐ IUD

Declaration of Informed Consent:

With my signature,

I declare that I was briefed By Dr. _____
About the nature importance and implications of the diagnostic/
genetic test and that I give my concern to the following diagnostic/
genetic analysis and to the collection of the blood and tissue samples
needed for this purpose. And my consent to the communication of my
data to a medical billing/invoicing purpose

This is my consent _____ Date: _____
(signature of Patient/Guardian)

For Laboratory Use only:

Report Type

☐ Urgent ☐ Regular

Sample Type

☐ LBC ☐ Slides ☐ Others: _____

No. of Sample Received _____

Sample Received / Checked by: _____

Date/Time: _____

Technician: _____

Dr. LEILA HAMID MEDICAL CENTRE

Tel. 44817651 / 44817652 - Fax : 44812796

Al Salam Street - North Muaither Villa No. 24770 (76)

P.O. Box 2505 - Doha - Qatar



كرد. ليلي حامد الطبي

تليفون : ٤٤٨١٧٦٥٢ / ٤٤٨١٧٦٥١ - فاكس ٤٤٨١٢٧٩٦

شارع السلام - معيدن الشمالي فيلا رقم ٢٤٧٧٠ (٧٦)

ص.ب ٢٥٠٥ - الدوحة - قطر

E-mail: dra.leila_medcenter@yahoo.com

Notification Request for Surgery

Date : 15/8/17 File No.: 017686

Patient's Name : Aljazi Salem AlAsnad

Nationality : Q Age : 32 Sex : F

QID # 2846240008 Tel # 50223311

Diagnosis : Multipara & Rectocele

Procedure/Operation: Postern vaginal wall repair

Anesthesia: General ☐ Local ☒ Spinal ☐ Epidural ☐

Date & Time of Operation: 21.8.2017 8 AM

Expected Duration of Operation: 40-50 mins

Additional Requirements: Gentamycin 120mg IV Pre-op

Hospitalization Yes ☐ No ☒

Expected Period of stay in Hospital:

Accommodation: Royal Suite ☐ VIP Suite ☐ Suite ☐ Deluxe ☐

Regular ☐ Day Care ☒ I.C.U. ☐ OB-Gyn ☐

Doctor / Surgeon's Name: Dr. Leila H. Bashir

Signature:

Department: OB/GYN





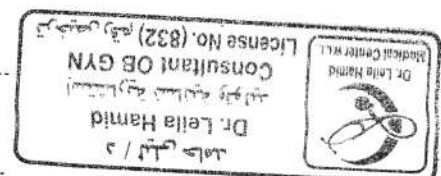

DR. LEILA HAMID MEDICAL CENTER
Tel. 44817651/44817652 - Fax: 44812796
Al Salam Street - North Muaither Villa No. 24770 (76)
P.O. Box 2505 - DOHA - QATAR

AL EMADI HOSPITAL

File No.: 208768

Name: AL JAZI SALEM AL-ASWAD -
Sex: Female Old File No:
Date: 07/09/1984

DOB: 07/09/1984

OPERATION NOTES

Nationality: _____ Age: 32 File No. _____
Consultant / Surgeon: DR. Leila Sex: _____
Anesthesia Consultant / Anesthesiologist: Dr. Jala Assistant: N/A
Scrub Nurse/s: Noura, Samar Anesthesia Tech: Taher
Date: 21/8/17 Circulating Nurse/s: Cyri, Lorn

Pre-Op Diagnosis: Rectocele Time Anesthesia Started: 8:30 am
Post-Op Diagnosis: repeat post repair Time Anesthesia Finished: 9:10 am
Time Surgery Started: 8:35 am
Time Surgery Started: EMM 9:10 am

Procedure:

Posterior vaginal wall repair

Findings:

local + sedation
Under GA and in lithotomy Position. The patient cleansed and draped 40 ml xylocaine, chaircaine, adrenaline is infiltrated locally.

Mucocutaneous junction opened transversely / longitudinally for about three cm. Vaginal mucosa dissected up to about five cm. below posterior formix through the plane of cleavage and laterally to expose the perirectal fascia. Triangular flap of vaginal mucosa cut and the mucosal edges are approximated by vicryl Bar locked stitches till the perineum hymenal ring which is rejoined. Perirectal fascia is approximated by vicryl 1 simple and inverted stitches.

The Perineal muscles are approximated by vicryl 2/0 & 00 simple and inverted stitches.

Mucocutaneous junct rejoined perineal skin closed by mattress stitches.

Bleeders untreated since local infiltration + ooze

Blood loss about 200-300 ml

Count complete

Specimen to show to the patient

Comment:

fragile tissue
oozes even from local injec.
vaginal pack left inside
Drigone pack = 500ml infiltrated



Attending Physician Notes

Patient's Name : Aljazi Salem Alaswad File No. : 017686 Age : 32 Gender : F

Dx:..... **Allergies :**.....

Date	Time	Notes	Dr. Sig.
21.8.17		P6+A - LARS 2017/2017 clo wide vagina & introitus requests posthym repair did not complete her family PH irrelevant MH insignificant AFE G - good, skin, yellow ⊕ system exam free <u>PRC SHE:</u> Sharp perineum. e-wide introitus moderate rectocele for medu repair, on request, under local Hb 10.9 gm/dL	



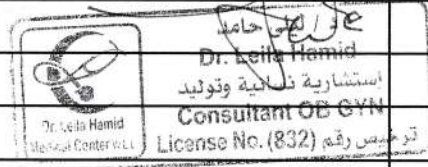

DR. LEILA H. MEDICAL CENTER W.L.L

Tel. 44817651/ 44817652 - Fax: 44812796

Al Salam Street - North Muaither

Villa No.: 80 & 82



مركز د. ليلى حامد الطبي د.م.م.

تليفون: ٤٤٨١٧٦٥١ / ٤٤٨١٧٦٥٢ - فاكس: ٤٤٨١٢٧٩٦

شارع السلام - معيذر الشمالي

فيلا رقم: ٨٠ و ٨٢

وصفة طبية Prescription

No

Date: 03 JAN 2022 التاريخ:

Patient's name: Aljazi Salem اسم المريض:

File No.: 017686. رقم الملف:

Age: 38yrs. العمر: 38 years

Rx

- Dalacin vag. ovules 1x1x 3days.

- T. Azithromycin 250mg @ together in a day x 3 days.

- Lomexin vag. ovules 1000mg after 1wk.

- Daflon tab (1500mg) BD x 5day

[Handwritten signature]

Doctor's signature:

Email: dr.leilamedcenter@gmail.com

Mobile: 55868523



وصفة طبية Prescription

11 SEP 2017

Date: التاريخ :

Patient's Name: Aljazi Salem اسم المريض :

File No. : 017686 رقم الملف :

Age : 32 yrs. Post op - العمر :

Rx

kenatol

ص.ح.ف.ر.ب.ل. ١٥

circulaton

ص.ح.ف.ر.ب.ل. ١٥

Hyperemesis

11 wks. pregnant

Hyperemesis

Doctor Signature :



وصفة طبية Prescription

Date: 15/8/17 التاريخ:
Patient's Name: Alya Salem اسم المريض:
File No.: 017686 رقم الملف:
Age: 32 yrs. POC العمر:

Rx

Meiact tab 200mg

كل ١٢ ساعة
طبيب

Betadine skin care

Betadine Spray Powder

Cealforte Cream

مرتين كل يوم
١-١٢ ساعة

Amikrac 50mg tab

كل ١٢ ساعة
٥-٥

Voltaren Supp 100mg Rectal

Agiolax Granules

كل ١٢ ساعة

Gentamycin 120mg 2amp Pre-op

Doctor Signature :

Dr. Leila