



File No.: 038748

Nationality: Q

## GYNAECOLOGICAL SHEET

DR. LEILA HAMID MEDICAL CENTE

File No: 038748

NAME: SAFIA ABDULHADI ALI ALMARRI

ID NO: 28563404284

MOB: 55551008

SEX: FEMALE

ADDRESS: MAEZER

Age: 38 yrs

Marital Status: 20 yrs

band's Name: Aylan Saeed Almarri

Mobile Phone:

Residence Phone:

### SYMPTOMS:

- She wants to do monaliza & to insert loop.  
- not lactating now. she was told about it's all cons. & pros in details - Told that she need post-repair

Medical History: diabetic on glucophage 500mg twice/d. P.H. D & C F.H. MCOM + HTM + F.

### MENSTRUAL HISTORY:

Menarche: 13 yrs L.N.M.P 22-4-24 Am

Menstrual Habits: regular - last for 7 days every month.

Menstrual Symptoms: 25 p dysmenorrhea. Menopause:

Parity: P 8 Abortion 1 Ectopic LCB 8 months

♀ 5 ♂ 3 AU MVPs, a/w

### EXAMINATION

General Examination: Ht. 154.5 cm Wt. 58.9 Kg BMI Kg/m<sup>2</sup> Bp 120/80 mm Hg

cooperative, not pale.

Chest, C.V.S.

MAD

Abdomen:

Soft

Breasts: not examined.

**PELVIC EXAMINATION:** wide introitus & ugly episiotomy repair, wide

Speculum Exam. vagina - mild cysto rectocele - A/V normal size uterus

Bimanual Exam. normal size, ant. CX, E looks normal. Hystero-metry

Rectal Exam. 2mm. Copper T inserted smoothly. thread ~ 2cm

Investigation Requested: insertion done under CUS guidance.

US post insertion - A/V normal size uterus, ET 7-5mm  
loop in place - normal ovaries & small follicles. no cyst.

Diagnosis:

A loop insertion

Plan of Management:

Pt reassured. loop inserted smoothly. Pt told that monaliza will not benefit, she need surgical tightening, referred

Next Appointment:



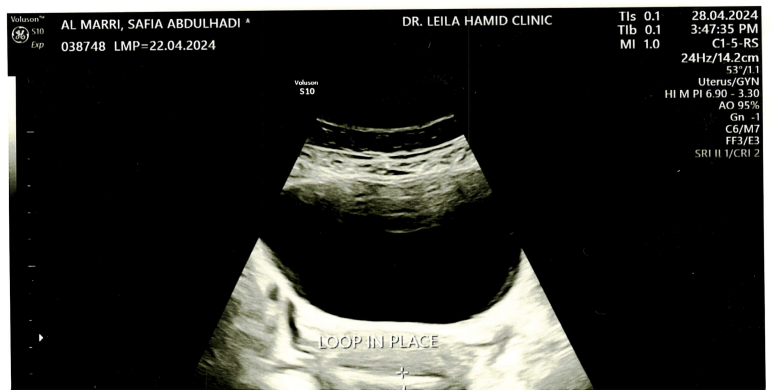

DR. LEILA H. MEDICAL CENTER W.L.L

Tel. 44817651/ 44817652 - Fax: 44812796  
Al Salam Street - North Muaither  
Villa No.: 80 & 82



مركز د. ليلي حامد الطبي د.م.م.

تليفون: ٤٤٨١٧٦٥١ / ٤٤٨١٧٦٥٢ - فاكس: ٤٤٨١٢٧٩٦  
شارع السلام - معيذر الشمالي  
فيلا رقم: ٨٠ و ٨٢

## وصفة طبية Prescription

No

28 APR 2024

التاريخ: \_\_\_\_\_  
Date: \_\_\_\_\_

إسم المريض: Sofia Abdulhadi  
Patient's name: \_\_\_\_\_

رقم الملف: 038748  
File No.: \_\_\_\_\_

العمر: 38 years A Cervicitis  
Age: \_\_\_\_\_

Rx

Betadine vaginal supps. (14)

تقريباً ١٤ قرصاً من البتادين

٥ ليالٍ متتالية . بين ليالي

المرحلة التالية

Doctor's signature: \_\_\_\_\_

Email: dr.leilamedcenter@gmail.com  
Mobile: 55868523