



File No.: 038753

Nationality: Q

GYNAECOLOGICAL SHEET

DR. LEILA HAMID MEDICAL CENTE

File No: 038753

NAME: REFAA ALI SALEM ALMARRI

ID NO: 28041400006

MOB: 55287446

SEX: FEMALE

ADRESS : AIN KHALID

Age: 43 yrs

Marital Status: 23 yrs

band's Name: Rashid Ali Almarri

File Phone:

Residence Phone:

SYMPTOMS:

irregular cycle since last 3 months
 frequent cycle each 10-14 days (each episode continue for 6-7 days) - New onset dyspareunia - No abnormal vaginal discharge or post coital bleeding - NA on contraception

Medical History: NA significant

P.H. 7 CLS

F.H. NA significant

MENSTRUAL HISTORY:

Menarche: 13 Y-S

L.N.M.P

22-4-24

Menstrual Habits: Regular

cycle 30 days - 6 days

Menstrual Symptoms:

Menopause:

Parity: P 7

Abortion 0

Ectopic

LCB 4 X-S

♀ 3

♂ 4

EXAMINATION

General Examination: Ht 153 cm

Wt. 83.8

Kg BMI

Kg/m² Bp

120/70 mm Hg

well - coordinated - clinically NA

Chest, C.V.S.

NAD

Abdomen:

NAD

Breasts:

NAD - no galactorrhoea.

PELVIC EXAMINATION:

Speculum Exam.

normal vulva, vagina & cervix - minimal vaginal bleeding -

Bimanual Exam.

Rectal Exam.

Investigation Requested:

TUS - Bulky uterus & cavity distended Endometrium
 NA well defined P & B myo uterine = 4.89 - normal
 ovary - Rt ovary is simple cyst 3.9 x 3.7 cm, + + + EFCS
 BHC - m

Diagnosis:

Rt ovarian cyst (simple) & menorrhagia

Plan of Management:

prolute N tubs 1x2x14 & for Rescan in 1 wk

Next Appointment:

1 wk

DR. LEILA H. MEDICAL CENTER W.L.L

Tel. 44817651/ 44817652 - Fax: 44812796

Al Salam Street - North Muaither

Villa No.: 80 & 82



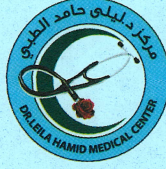

مركز د. ليلى حامد الطبي د.م.م.

تليفون: ٤٤٨١٧٦٥١ / ٤٤٨١٧٦٥٢ - فاكس: ٤٤٨١٢٧٩٦

شارع السلام - معيذر الشمالي

فيلا رقم : ٨٠ و ٨٢

وصفة طبية Prescription

No

28 APR 2024

Date: التاريخ:

Patient's name: Refaa Ali Salem: اسم المريض:

File No.: 038753: رقم الملف:

Age: 43 years / men: العمر:

Rx

Amoxicillin 500mg
1x 2x 14
حبوب مضاد حيوي
أ. س. عينا

Doctor's signature:

Email: dr.leilamedcenter@gmail.com

Mobile: 55868523