



OUTPATIENT ASSESSMENT FORM

DATE: 28 JUL 2024 TIME: 19:07

File No: 039 278

Name: mulham Ahmad Alali Sex: male Nationality: Syria Age: 38 yrs old
 Occupation: LCB Marital Status: married
 QID. No: 28576001551 Husband's / Wife's Name: Abcar Soufi
 Address: Al markriya Mobile No: 3397697 Residence Phone:

Pulse	BP	Temperature	Respiratory Rate:	Weight Height	Pain Score	Head Circum (Pedia)	Nurse ID/Signature

Presenting complain and duration :

frequency & urgency for urination 5y.
 Pain at tip of glans penis

History of Present Illness :

Condition started 5 years ago & during
 tip of penis & urgency and frequency

Allergies: ☐ Medication ☐ No ☒ Yes ☐ Food ☐ No ☐ Yes

Others If Yes, Specify:

Fluconazole 150mg 1/week

Past History (Medical / Surgical / Psychological): ☐ No ☐ Yes If Yes Specify

no history of sexual relation

Review Of Systems: ☒ Not Significant ☐ Significant Specify:Family History: ☒ No ☐ Yes If Yes SpecifyCurrent Medications: ☒ No ☐ Yes If Yes Specify

1. 4. 7.

2. 5. 8.

DATE	FOLLOW UP	NEXT VISIT
08 AUG 2024	clamypho ^{19A 0-5} not deleted 19A 3-0 u a nic US' repro cyst both legs R. Melonigale 500 b.d. 10 day Doagyl 100 m cr 0-d 1x10 To be seen at 8/9/2024 @ UIC	



مختبرات ألف
Alpha laboratories W.L.L
For Best Quality

SEROLOGY

61854

Name : MULHAM AHMAD ALALI
Sex/Age : M/ 38 y / 1 m / 1 d
Nationality : Syria
Sample Col. : At Lab
Ref. By Dr. : DR.LEILA
Ref. By Clinic : DR.LEILA

Lab No : 225602
AL No : 61854
Entrance Tm: 28-JUL-2024 21:06:01
Exit Date : 08-AUG-2024 16:23:02
Ext. Ref. Num.: 039278

TEST	RESULT	UNIT	REFERENCE VALUE
Chlamydia trachomatis IgA	0.3 (Negative)	Index	Negative: < 0.8 Positive: >= 1.1
Chlamydia trachomatis IgG	3.0 (Negative)	U/ml	Negative: < 16 Positive: >= 22

There is NO evidence of an acute or earlier infection with chlamydia trachomatis.
If clinically adjusted we recommend a DNA-test by PCR and/or a serological follow-up in 2-3 weeks.

The test is outsourced to SYN Laboratories, our collaborative Lab in Germany.

Lab Tech Name. : CAMILLE

Al-Waab - Doha - Qatar - P.O.Box : 21746
Tel : +974 44883998 - Mob: +974 66991393
Website : www.alphalabsqatar.com
E-mail : info@alphalabsqatar.com



ISO 9001:2015
Quality Management System
ISO 15189:2012
Medical Laboratories Management System



AL ARABI LABORATORY & RADIOLOGY

Laboratory Tests | CT Scan | MRI | Ultrasound | X-Ray

Laboratory complies with external Q. C. program (EQAS - USA & RIQAS - UK)

**المركز العربي للأشعة والمختبرات الطبية**

تحاليل طبية | الأشعة المقطعية | الرنين المغناطيسي | موجات صوتية | أشعة

المختبر يطبق معايير الجودة الدولية الأمريكية والبريطانية

REPORT

Patient Name	: MULHAM AHMAD ALALI	Gender/Age	: M / 39 Y / 6 M / 15 D
File No.	: 2587395	Site	: Madinat Khalifa
Nationality	: Syrian	Visit Number	: MKH211813
ID No.	: 28576001551	Accession No	: 138493
Exam Name	: SCROTAL U SOUND	Exam Date	: 29/07/2024 11:08AM
Referred By	: Dr. Salwa Elgaly Musa(P15548)	Finalized By	: MOHAMMAD ABDIN ZIN ALABDIN LIC No P5627(MALABDIN)

DUPLEX DOPPLER EXAMINATION OF THE SCROTUM

- Right testis shows normal size, shape and fine homogeneous echopattern measuring 47.6x22.2x29.4 mm. No evidence of focal cystic or solid masses. No evidence of pathological calcifications.
- Left testis show normal size, shape and fine homogeneous echopattern measuring 43.2x22.7x29.4 mm. No evidence of focal cystic or solid masses. No evidence of pathological calcifications.
- Bilateral epididymal small cysts measures 3.8x2.6 mm in right side and 9.9x3.5 mm, otherwise; Normal size and echopattern of the epididymis on both sides.
- No dilatation in the pampiniform plexus veins on standing and supine positions and show no retrograde blood flow on Valsalva maneuver.
- Bilateral minimal amount of hydrocele more prominent on right side.

Impression:

- Bilateral epididymal small cysts measures 3.8x2.6 mm in right side and 9.9x3.5 mm.
- Bilateral minimal amount of hydrocele more prominent on right side.
- Otherwise; normal scrotal ultrasonography study.

Prepared by: Dr. MOHAMMAD ZIN ALABDIN LIC No P5627 (Radiologist), 29-Jul-2024 11:33

Approved by: Dr. MOHAMMAD ZIN ALABDIN LIC No P5627 (Radiologist), 29-Jul-2024 11:33

Dr. Mohammad Zin Al Abdin
Specialist
Diagnostic Radiology
License No.P5627

The report is electronically verified.

*****End Of Report*****

Madinat Khalifa South

Tel.: +974 4486 8675

Fax.: +974 4487 6227



Our Location

هاتف : ٩٧٤ ٤٤٨٦ ٨٦٧٥

الفاكس : ٩٧٤ ٤٤٨٧ ٦٢٢٧

مدينة خليفة الجنوبية

AL ARABI LABORATORY & RADIOLOGY

Laboratory Tests | CT Scan | MRI | Ultrasound | X-Ray

Laboratory complies with external Q. C. program (EQAS - USA & RIQAS - UK)

**المركز العربي للأشعة والمختبرات الطبية**

تحاليل طبية | الأشعة المقطعية | الرنين المغناطيسي | موجات صوتية | أشعة

المختبر يطبق معايير الجودة الدولية الأمريكية والبريطانية

REPORT

Patient Name	: MULHAM AHMAD ALALI	Gender/Age	: M / 39 Y / 6 M / 15 D
File No.	: 2587395	Site	: Madinat Khalifa
Nationality	: Syrian	Visit Number	: MKH211813
ID No.	: 28576001551	Accession No	: 138492
Exam Name	: PELVIC U SOUND	Exam Date	: 29/07/2024 11:08AM
Referred By	: Dr. Salwa Elgaly Musa(P15548)	Finalized By	: MOHAMMAD ABDIN ZIN ALABDIN LIC No P5627(MALABDIN)

PELVIC ULTRASONOGRAPHY STUDY

- Prostate: Is normal in sizes, its volume= 18.1 ml. Midline prostatic small well-defined cyst with clear content measures 11.7 mm in diameter, No other definite focal lesions or calcifications. No indentation upon the urinary bladder base. No evidence of area of abnormal echogenicity noticed.
- Urinary bladder: Is regularly filled of symmetrical basal wall. No intraluminal focal defect or infiltrating mass lesion detected. Pre void volume= 177 ml and post void volume= ml. There is no residual urine post void.
- Seminal vesicles: are normal in size and homogenous echopattern. No evidence of abnormal cystic lesion or calcification noticed.

Impression:

- Midline prostatic small well-defined cyst with clear content measures 11.7 mm.
- Otherwise; Normal pelvic ultrasonography study.

Prepared by: Dr. MOHAMMAD ZIN ALABDIN LIC No P5627 (Radiologist) ,29-Jul-2024 11:20

Approved by: Dr. MOHAMMAD ZIN ALABDIN LIC No P5627 (Radiologist),29-Jul-2024 11:20

Dr. Mohammad Zin Al Abdin
Specialist
Diagnostic Radiology
License No.P5627

The report is electronically verified.

*******End Of Report*******

Madinat Khalifa South

Tel.: +974 4486 8675

Fax.: +974 4487 6227



Our Location

هاتف : ٩٧٤ ٤٤٨٦ ٨٦٧٥

الفاكس : ٩٧٤ ٤٤٨٧ ٦٢٢٧

مدينة خليفة الجنوبية

GULF LABORATORY & RADIOLOGY

Laboratory Tests | CT Scan | MRI | Ultrasound | X-Ray

Laboratory complies with external Q. C. program (EQAS - USA & RIQAS - UK)



مختبر الأشعة الخلية

تحاليل طبية | الأشعة المقطعية | الرنين المغناطيسي | موجات صوتية | أشعة

المختبر يطبق معايير الجودة الدولية الأمريكية والبريطانية

Patient Name : **MULHAM AHMAD ALALI**
File No : 2587395
Visit No : MKH206067
Consultant : Dr. Abdkafi Hesham ALNefawi

Age : 39 Year(s) 4 Month(s) 25 Day(s)
Gender : Male
QID : 28576001551
Sample Date : 10/06/2024 11:36:09 AM

Urine Analysis

Colour	: Straw	Protein	: Negative
Appearance	: Clear	Glucose	: Negative
Specific Gravity	: 1.005	Bilirubin	: Negative
Reaction, pH	: 5.0	Urobilinogen	: Normal
Nitrite	: Negative	Ketone	: Negative
Blood	: Negative		

MICROSCOPY

W.B.C.	0 - 1	0 - 5 / HPF
R.B.C.	0 - 1	0 - 5 / HPF
Epithelial Cells	Occasional	
Mucus	Nil	
Casts	Nil	Nil
Crystals	Nil	Nil
Parasites	Nil	Nil
Bacteria	Nil	Nil

Comments:

Result Date/Time : 10/06/2024 04:22:14 PM

Lab Tech : MAJIDA SALEEM VEETIL

Dr. Fawzia Mohamed Elsayed Elnemr
Specialist
Laboratory Medicine/Medical Biochemistry
License No.P1518

Dr.FAWZIA MOHAMED ELNEMR

This electronic copy of your tests result has been finalized by the laboratory director.The original signed copy is available at the laboratory.

AL Kinana St. - Al Nasr

Tel.: +974 4442 0900

Fax.: +974 4442 1900



شارع الكنانة - النصر

هاتف: +٩٧٤ ٤٤٤٢ ١٩٠٠

الفاكس: +٩٧٤ ٤٤٤٢ ١٩٠٠

Al Maadeed St. - Al Mamoura

Tel.: +974 4416 0222

Fax: +974 4416 0333



شارع المعاضيد - المعمورة

هاتف: +٩٧٤ ٤٤١٦ ٠٢٢٢

الفاكس: +٩٧٤ ٤٤١٦ ٠٣٣٣

Al Aziziya- Al Waab St.

Tel.: +974 4450 0074

Fax: +974 4460 3040



شارع الوعب، العزيزية

+٩٧٤ ٤٤٥٠ ٠٠٧٤

+٩٧٤ ٤٤٦٠ ٣٠٤٠

نموذج الموافقة المستنيرة

موافقة على العلاج الطبي

أوافق و أوجة الطبيب / الطيبة المعالج لي لمقابلتي وأجراء الكشف علي والقيام بتشخيصي ومعالجتي بالأدوية أو العقاقير أو عمليات إن إحتاج الأمر ، وأنا أدرك أن من مسؤوليتي الحضور في الوقت المحدد لمواعيدي واتباع أوامر الطبيب المعالج لي كما أدرك بأنني لدي الحق في طلب رأي ثاني لو لم أكن راضيا / راضية عن الرعاية المقدمة لي.

وأوافق على أي اجراء فحص طبي إن طلب مني من أجل تقديم رعاية طبية صحيحة.

وقد قرأت ووافقت على نموذج الموافقة المستنيرة حسب تعليمات وزارة الصحة العامة.

اسم المريض / المريضة: مريم العلي

التاريخ: 28-07-2024

ملف رقم:

التوقيع:

State of Qatar
Residency Permit



دولة قطر
رخصة إقامة



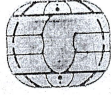

ID. No: 28576001551

D.O.B: 15/01/1985

Expiry: 13/09/2024

Nationality:

Occupation:

سوري
SYRIA

مندوب مبيعات



الاسم: ملهم احمد العلي

Name: MULHAM AHMAD ALALI

Passport Number:

N015395352

Passport Expiry:

03/11/2024

Serial No.

173214052168A127

Residency Type:

عمل

Employer:

مجموعة لادان القابضة

مدير عام الجنسية والمغتربين والشؤون القانونية
General Director of Nationality,
Borders & Expatriates Affairs

توقيع حامل البطاقة
Holder's Signature





SEROLOGY



Name : MULHAM AHMAD ALALI
Sex/Age : M/ 38 y / 1 m / 1 d
Nationality : Syria
Sample Col. : At Lab
Ref. By Dr. : DR.LEILA
Ref. By Clinic : DR.LEILA

Lab No : 225602
AL No : 61854
Entrance Tm: 28-JUL-2024 21:06:01
Exit Date : 08-AUG-2024 16:23:02
Ext. Ref. Num.: 039278

TEST	RESULT	UNIT	REFERENCE VALUE
Chlamydia trachomatis IgA	0.3 (Negative)	Index	Negative: < 0.8 Positive: >= 1.1
Chlamydia trachomatis IgG	3.0 (Negative)	U/ml	Negative: < 16 Positive: >= 22

There is NO evidence of an acute or earlier infection with chlamydia trachomatis.
If clinically adjusted we recommend a DNA-test by PCR and/or a serological follow-up in 2-3 weeks.

The test is outsourced to SYN Laboratories, our collaborative Lab in Germany.

Lab Tech Name. : CAMILLE