



File No.: 038940

Nationality: Q

GYNAECOLOGICAL SHEET

DR. LEILA HAMID MEDICAL CENTER

File No: 038940

Name: MALEEHA SALEM MUBARAK

QID No: 25363400678 Sex: Female

Mob: 59994868

Address: Umm Sillal



Age: 33

Marital Status: DIVORCED

and's Name:

le Phone: 59994868

Residence Phone:

SYMPTOMS:

occasional vulval itching & dryness
wants Ht + wants to check as internet to have
uterine Fibroids. No vaginal bleeding or
abnormal discharge.

Medical History: - DM > 20 Yrs on oral Ht P.H. surgeries Rt Leg
- HTN > 5 Yrs on Ht F.H. -

MENSTRUAL HISTORY:

Menarche: / L.N.M.P. menopause 10 X-5

Menstrual Habits: /

Menstrual Symptoms: / Menopause:

Parity: P 3 Abortion 0 Ectopic LCB 28 Yrs



3

EXAMINATIONGeneral Examination: Ht. 153 cm Wt. 98.6 Kg BMI Kg/m² Bp 100/70 mm Hg

looks her age, coop. overweight

Chest, C.V.S. abnormal heart beats & accentuated 2nd sound & extra beats

Abdomen: Scar of laparotomy + Marks of laparoscopy

Breasts: normal bilaterally

PELVIC EXAMINATION:

Speculum Exam. Cx of multi & big cervix polyp twisted &

Bimanual Exam. removed. labia full & monilia infection

Rectal Exam. pale vagina, no actual disch seen; monilia

Investigation Requested: Intertux noticed G.U.

TA Small BVF ut & calcified spots on ant & post wall
4 endomet G.B 8mm
T.V. ovaries Rt & Lt seen & difficulty Normal frage

Diagnosis: Monilia intertux & vulvitis -

Plan of Management: to control diabetes

? HbA1c

HbA1c 2/12 ago

Next Appointment:

Name : Maleeha Salem Mubarak
Lab. No. : 332430093
Contract. : Dr. Layla Bashir
Patient No. : 2160-038940
File No. :

Sample Date : 29/05/2024 14:58 PM
Report Date : 05/06/2024 18:39 PM

this sample was collected outside lab

Branch : Qatar Waab Age : 55 Year Sex : Female Int. No. : 4S24.3390

Pathology Unit

Biopsy (Small)

SPECIMEN:

Cervical polypectomy

CLINICAL DATA:

Twisted endocervical polyp

MACROSCOPY:

Received in a labelled container with patient identification and fixed in formalin, was a pedunculated polyp measured 1.5x1.5x0.5 cm, with rubbery, glistening, gray brown cut section, bisected. Entire specimen submitted in one cassette.

Cold Ischemia Time: Not written

Fixation Time: 24 hours

Prepared by : Dr. Marwa

Assisted by : Al

MICROSCOPY:

Benign endocervical polyp were seen showing dilated endocervical glands with heavy mixed inflammatory cells infiltration of squamous metaplasia.

Metaplastic epithelium showed spongiosis and acanthosis.

No atypia.

No malignancy.

DIAGNOSIS:

Cervical polypectomy:

Benign endocervical polyp with squamous metaplasia

COMMENT:

Clinical correlation please

Name : Maleeha Salem Mubarak
Lab. No. : 332430093
Contract. : Dr. Layla Bashir
Patient No. : 2160-038940
File No. :

Sample Date : 29/05/2024 14:58 PM
Report Date : 05/06/2024 18:39 PM

this sample was collected outside lab

Branch : Qatar Waab **Age** : 55 Year **Sex** : Female **Int. No.** : 4S24.3390
Pathology Unit

Biopsy (Small)

Verified By :

Dr. Delaram Mohammad
Mahmoud Arwlan
FRCPath ,License No. 2778

Dr. Delaram M. Mahmoud
Histopathology & Cytology
License No. 2778
Al Borg Laboratory



مختبرات البرج الطبية
Al Borg Medical Laboratories

Client Code

Date 29 / 05 / 24

PATHOLOGY REQUEST FORM

(Please complete required data for quality assurance)

Physician Data	Patient Data
Hospital/Clinic: Dr. Leila Hamid medical center	Name: Maleeha Salem mubarak
Physician Name: Dr. Leila Hamid	Age: 55yrs
Mob./Fax:	Nationality: Q
P.O.Box:	File No.: 038940
Email:	Telephone: 59994868

Surgical Specimen: twisted cx (endocervical) polyp for HHP	
Clinical data: P3+0 LCB 28yr = Divorced. c/o vaginal lesions itching dry + Diabetic uncontrolled. OLE looks normal benign polyp discovered by chance today	Previous investigations ☐ Previous Cytology ☐ Previous Biopsy ☐ Previous PAP smear ☐ Normal ☐ Abnormal Lab No. ()
Radiological Findings and Lab. Investigation:	
Provisional diagnosis: endocx polyp	
Signature	

Cytology (non Gynecology)

Date / /

☐ Conventional

☐ L B C

SPECIMEN SOURCE

☐ FNA

Site
No. of slides

☐ Body Fluids

- ☐ Pleural
☐ Peritoneal
☐ Pericardial
☐ CSF
☐ Nipple Discharge

☐ Urine

- ☐ Voided
☐ Catheterized

☐ Respiratory

- ☐ Sputum
☐ Bronchial Wash
☐ Rt.
☐ Lt.

☐ Synovial Fluid

- ☐ Source
☐ Rt.
☐ Lt.

☐ Others

CLINICAL DATA

RADIOLOGICAL FINDINGS

Signature

Date 29/5/2024

New Patient Registration Form

Full Name ليلى حامد صابر الإسم الكامل

Date of Birth 1984/1/1 تاريخ الميلاد

Marital Status ☐ Single / أعزب ☐ Married / متزوج ☐ Divorced / مطلق ☐ Widowed / أرمل

Gender: ☐ Male / ذكر ☒ Female / أنثى Nationality قطري الجنسية

Occupation المهنة

I.D Number رقم البطاقة الشخصية

Telephone No. (Home) رقم الهاتف المنزلي

Mobile Number 59994868 رقم الجوال

Emergency Contact Person أقرب الأقارب

Emergency Contact Number رقم هاتف

Address: Building No. 71 Zone No. 359 Street No. العنوان:

رقم البناية رقم المنطقة رقم الشارع العنوان:

How did you hear about our Center من أين سمعت عن مركزنا؟

☐ Advertisements / إعلانات ☐ Referral by doctor ☐ Friends & Relatives / أصدقاء وأقارب

☐ Others / أخرى

How do you want us to address you ? كيف تفضل أن نناديك ؟

☐ By Name / بالإسم ☐ By No / بالرقم ☐ Others (please specify) / حدد الطريقة التي تفضلها

I receive my Rights & Responsibilities ☐ إستلمت قائمة حقوق و مسؤوليات المريض

Signature التوقيع

File Number 038940

نموذج الموافقة المستنيرة

موافقة على العلاج الطبي

أوافق و أوجة الطبيب / الطبيبة المعالج لي لمقابلتي وأجراء الكشف علي والقيام بتشخيصي ومعالجتي بالأدوية أو العقاقير أو عمليات إن إحتاج الأمر ، وأنا أدرك أن من مسؤوليتي الحضور في الوقت المحدد لمواعيدي واتباع أوامر الطبيب المعالج لي كما أدرك بأنني لدي الحق في طلب رأي ثاني لو لم أكن راضيا / راضية عن الرعاية المقدمة لي.

وأوافق على أي اجراء فحص طبي إن طلب مني من أجل تقديم رعاية طبية صحيحة.

وقد قرأت ووافقت على نموذج الموافقة المستنيرة حسب تعليمات وزارة الصحة العامة.

اسم المريض / المريضة: **هليسة سالم فرج هبار**

التاريخ: **24 - 05 - 2029**

ملف رقم: **038940**

التوقيع:

د/ليلى حامد
Dr. Leila Hamid
استشارية نسائية وتوليد
ترخيص رقم P832

State of Qatar
ID. Card



دولة قطر
بطاقة إثبات شخصية



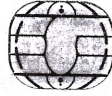

ID. No: 25363400675 الرقم:

D.O.B. 01/01/1953 تاريخ الميلاد:

Nationality: QATAR / قطريه الجنسية:

Date of expiry: 27/11/2027 الصلاحية:



الإسم: منيحه سالم فرج مبارك

Name: MALEEHA SALEM F MUBARAK

منطقة 53 - شارع 764 - مبنى 13

العنوان:

Serial No: 535826100F5132DF

الرقم المسلسل:

مدير إدارة الجنسية و وثائق السفر
Authority's signature

توقيع حامل البطاقة
Holder's signature



DR. LEILA H. MEDICAL CENTER W.L.L

Tel. 44817651/ 44817652 - Fax: 44812796
Al Salam Street - North Muaither
Villa No.: 80 & 82



مركز د. ليلى حامد الطبي ذ.م.م.

تليفون: ٤٤٨١٧٦٥١ / ٤٤٨١٧٦٥٢ - فاكس: ٤٤٨١٢٧٩٦
شارع السلام - معيذر الشمالي
فيلا رقم: ٨٠ و ٨٢

وصفة طبية Prescription

No

التاريخ: 29/05/24
Date: 29/05/24
إسم المريض: medeha selen arabk
Patient's name: medeha selen arabk
رقم الملف: 038940
File No.: 038940
العمر: 52 / Vulva Vaginitis
Age: 52 / Vulva Vaginitis

Rx

- Intravaginal capsules 1000 mg
كبسولات البين ١٠٠٠ ملغ

- Daktarin cream ①
دكتورين كريم

مسح خارجي ليلا مرة واحدة يوميا

- Kenalog cream
كينالوج كريم

مسح خارجي صباح ومساءً مرة واحدة يوميا

١٠

Doctor's signature: [Signature]

Email: dr.leilamedcenter@gmail.com
Mobile: 55868523



MEDICAL REFERRAL LETTER

GYNE AND GENERAL REFERRAL

To Doctor : Rumalah Hospital OPD (Cardiology clinic)

From : DR. LEILA HAMID MEDICAL CENTER

Patient's Name: Malecha Salem Mubarak

Age: 55 yrs Nationality: Qat

Is P: 3 Abortion: 0 Ectopic: 0

☐ HIGH RISK

☐ INF

☒ OTHERS abnormal heart sounds for seniors operation

Case Summary:

P2+0, Divorced, LCR 28yrs, known diabetic hypertensive on R presented to me e-vulva vaginitis but routine general exam revealed abnormal heart sound & extra beats (no complaints) - So advised to consult

Referred To:

☒ OPD

☐ ER

two weeks

specialist: for proper evaluation

Referred By: Leila Hamid Hassan

Doctor's Signature & Stamp

Date: 1.6.2024



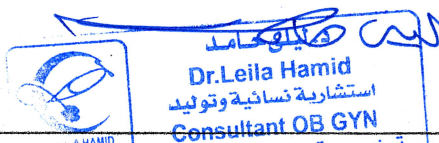

Name : Maleeha Salem Mubarak
Lab. No. : 332430093
Contract. : Dr. Layla Bashir
Patient No. : 2160-038940
File No. :

Sample Date : 29/05/2024 14:58 PM
Report Date : 05/06/2024 18:39 PM

this sample was collected outside lab

Branch : Qatar Waab Age : 55 Year Sex : Female Int. No. : 4S24.3390
Pathology Unit

Biopsy (Small)

SPECIMEN:

Cervical polypectomy

CLINICAL DATA:

Twisted endocervical polyp

MACROSCOPY:

Received in a labelled container with patient identification and fixed in formalin, was a pedunculated polyp measured 1.5x1.5x0.5 cm, with rubbery, glistening, gray brown cut section, bisected. Entire specimen submitted in one cassette.

Cold Ischemia Time: Not written

Fixation Time: 24 hours

Prepared by : Dr. Marwa

Assisted by : AI

MICROSCOPY:

Benign endocervical polyp were seen showing dilated endocervical glands with heavy mixed inflammatory cells infiltration of squamous metaplasia.

Metaplastic epithelium showed spongiosis and acanthosis.

No atypia.

No malignancy.

DIAGNOSIS:

Cervical polypectomy:

Benign endocervical polyp with squamous metaplasia

COMMENT:

Clinical correlation please



مختبرات البرج
Al Borg Diagnostics

Name : Maleeha Salem Mubarak
Lab. No. : 332430093
Contract. : Dr. Layla Bashir
Patient No. : 2160-038940
File No. :

Sample Date : 29/05/2024 14:58 PM
Report Date : 05/06/2024 18:39 PM

this sample was collected outside lab

Branch : Qatar Waab Age : 55 Year Sex : Female Int. No. : 4S24.3390

Pathology Unit

Biopsy (Small)

Verified By :

Dr. Delaram Mohammad
Mahmoud Arwlan

FRCPATH , License No. 2778

Dr. Delaram M. Mahmoud
Histopathology & Cytology
License No. 2778
Al Borg Laboratory

دقة التشخيص .. سرعة الأداء
Accurate .. Fast .. reliable Results